V1494



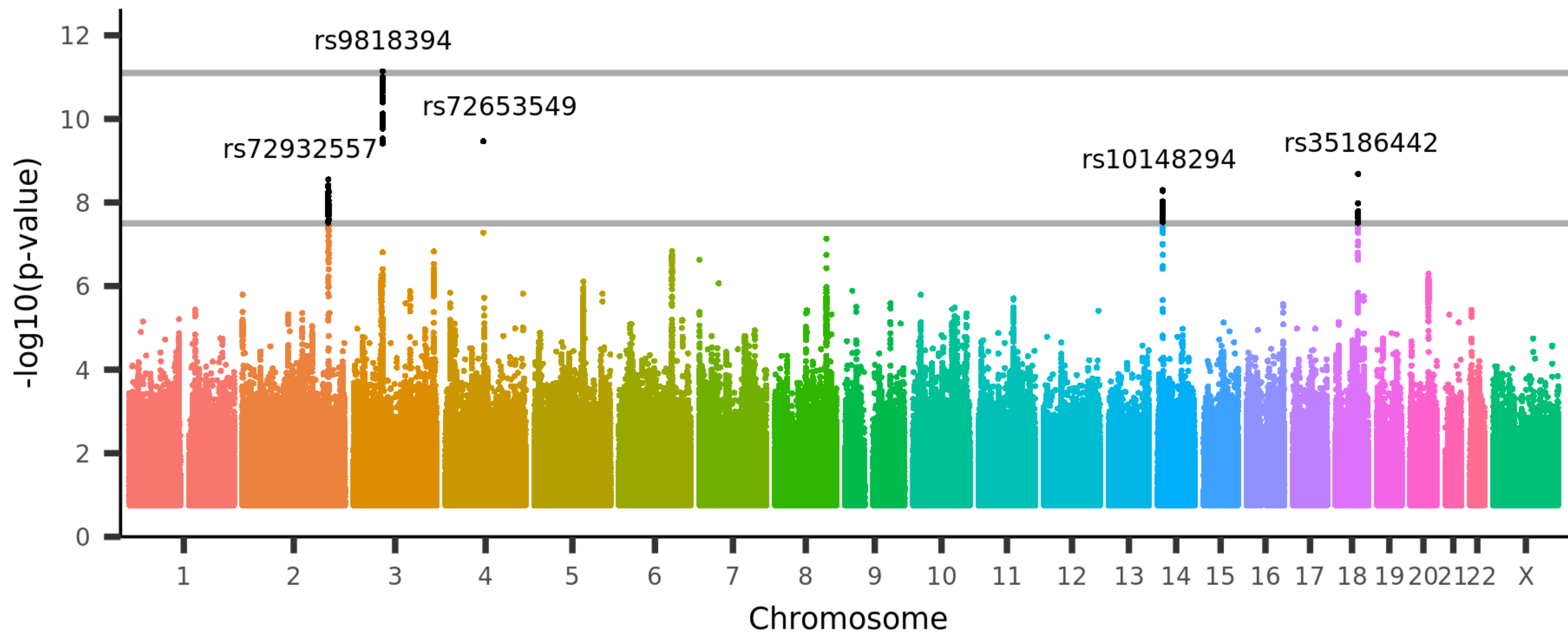

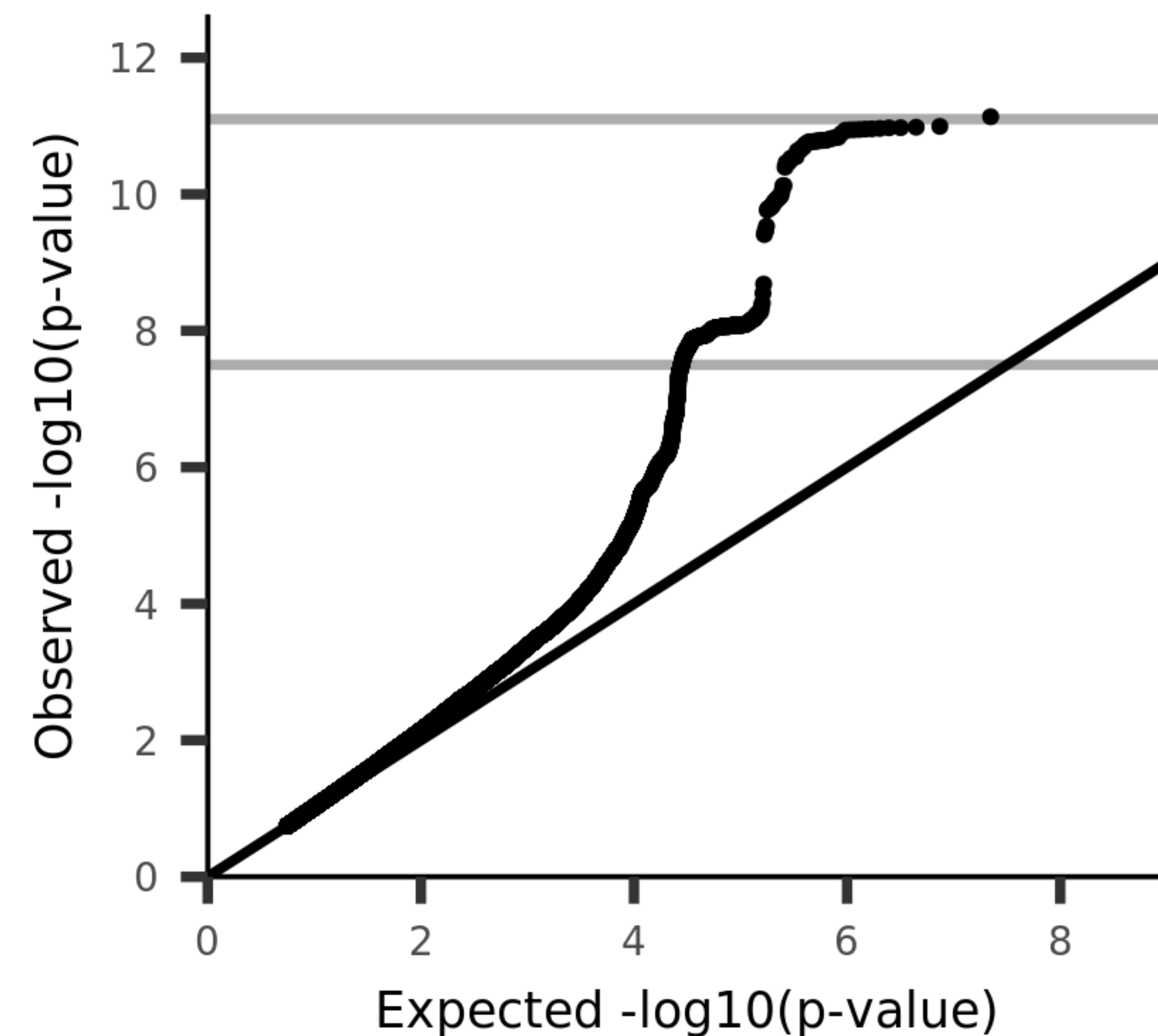

UKB\_ID 25098, (IDP\_dMRI\_TBSS\_FA\_Superior\_fronto-occipital\_fasciculus\_R)  
Mean FA (fractional anisotropy) in superior fronto-occipital fasciculus (right) on FA skeleton (from dMRI data)