V1495



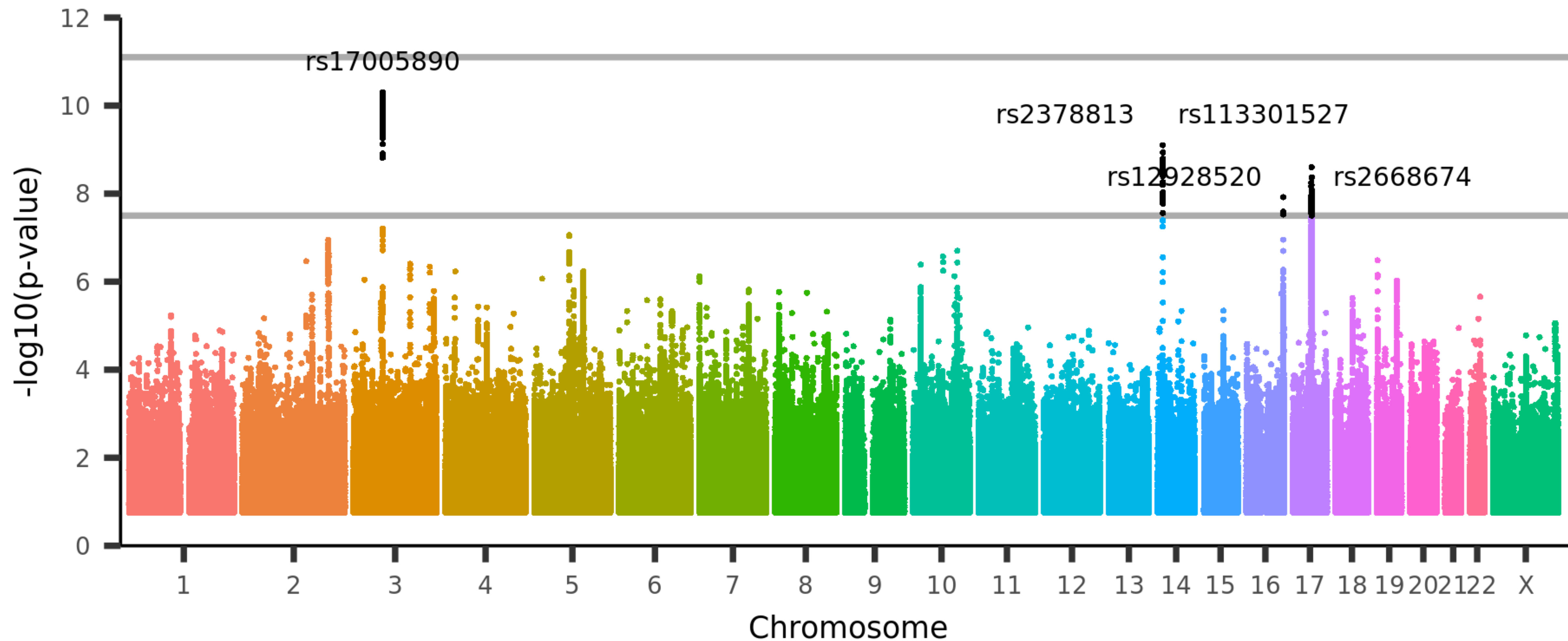

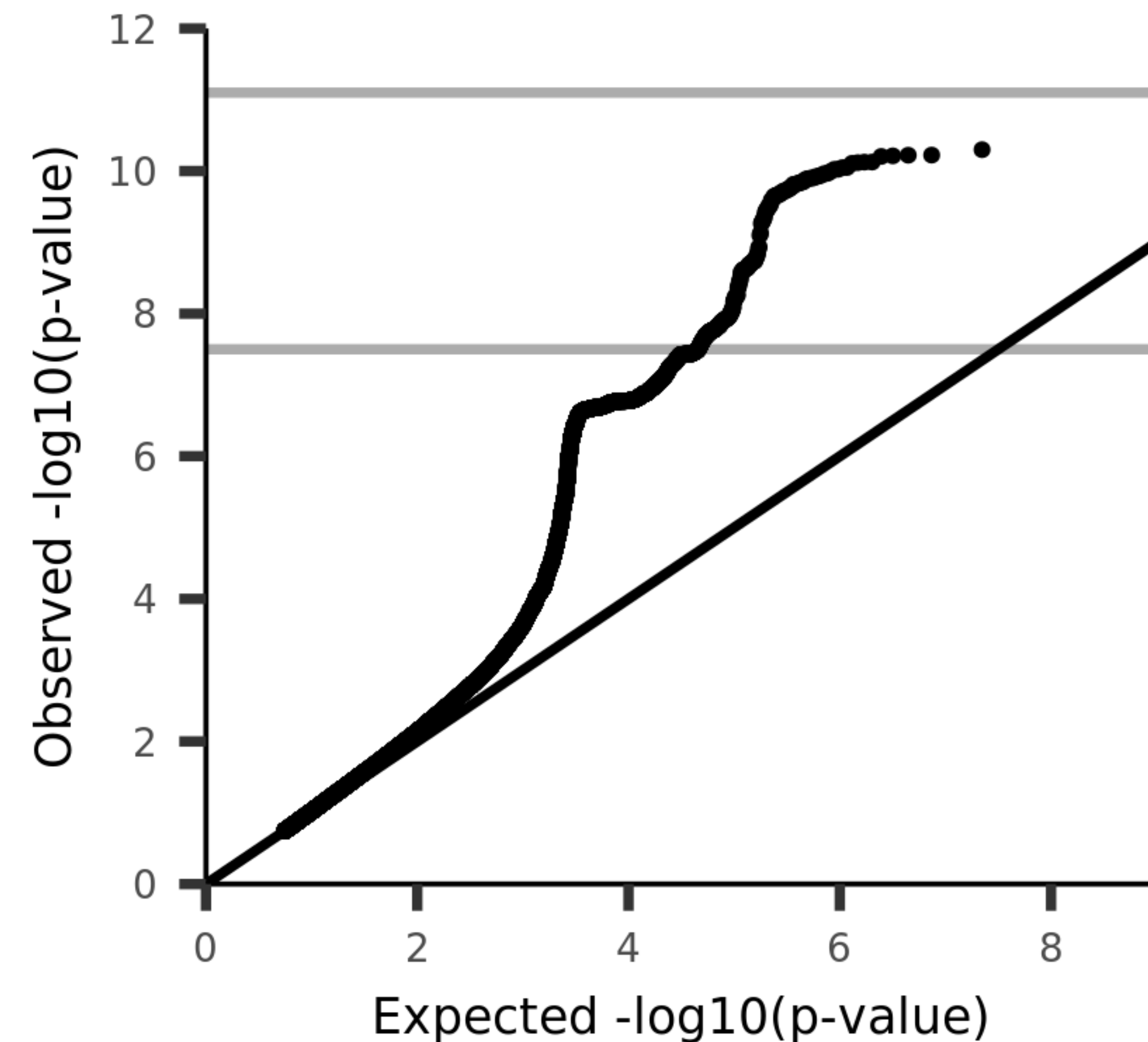

UKB_ID 25099, (IDP_dMRI_TBSS_FA_Superior_fronto-occipital_fasciculus_L)
Mean FA (fractional anisotropy) in superior fronto-occipital fasciculus (left) on FA skeleton (from dMRI data)