V1536



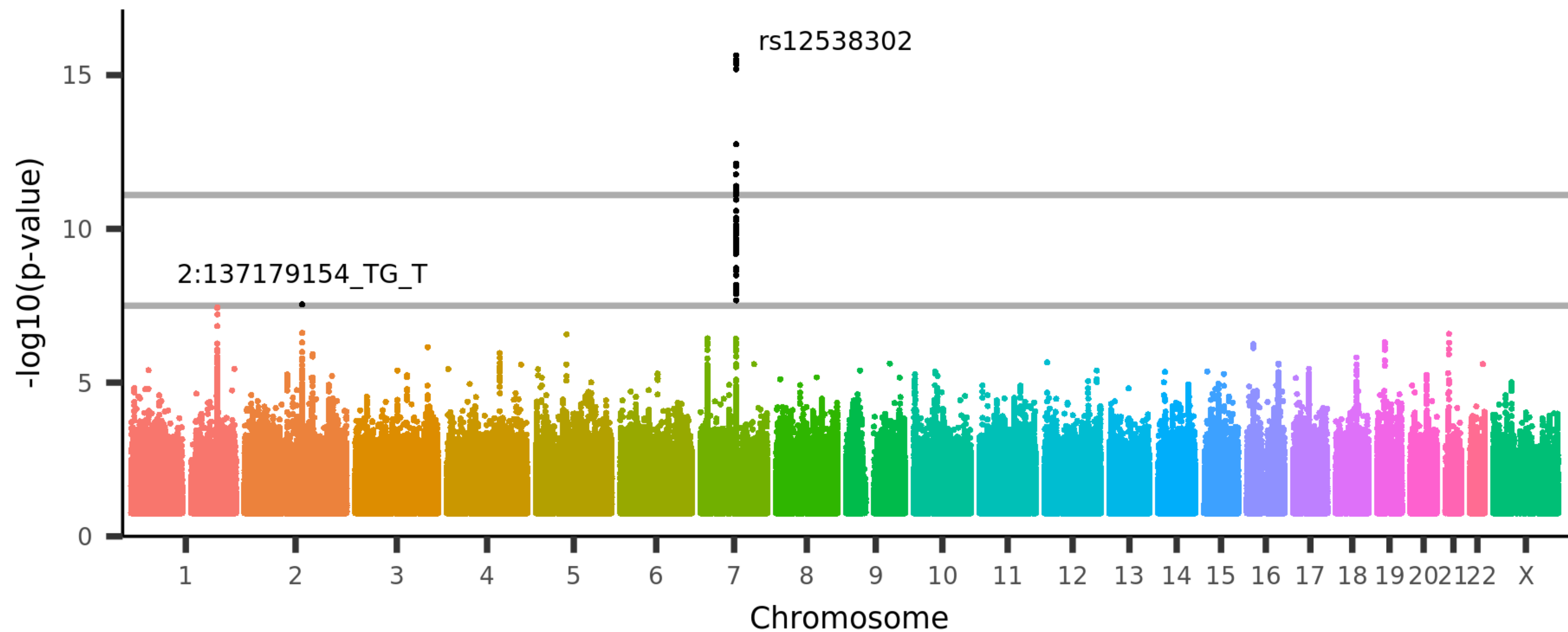

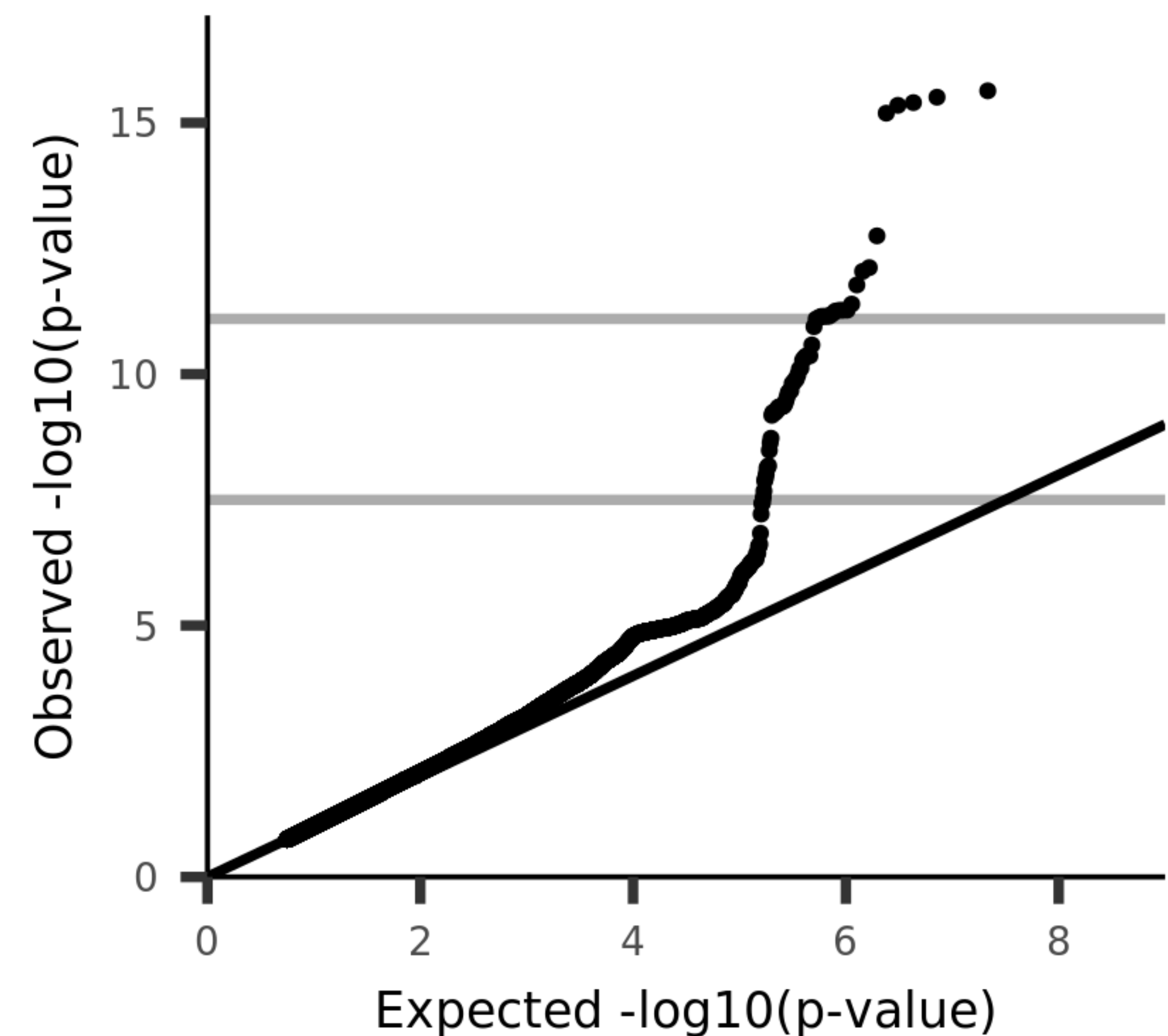

UKB_ID 25161, (IDP_dMRI_TBSS_MO_Medial_lemniscus_L)

Mean MO (diffusion tensor mode) in medial lemniscus (left) on FA (fractional anisotropy) skeleton (from dMRI data)