V1546



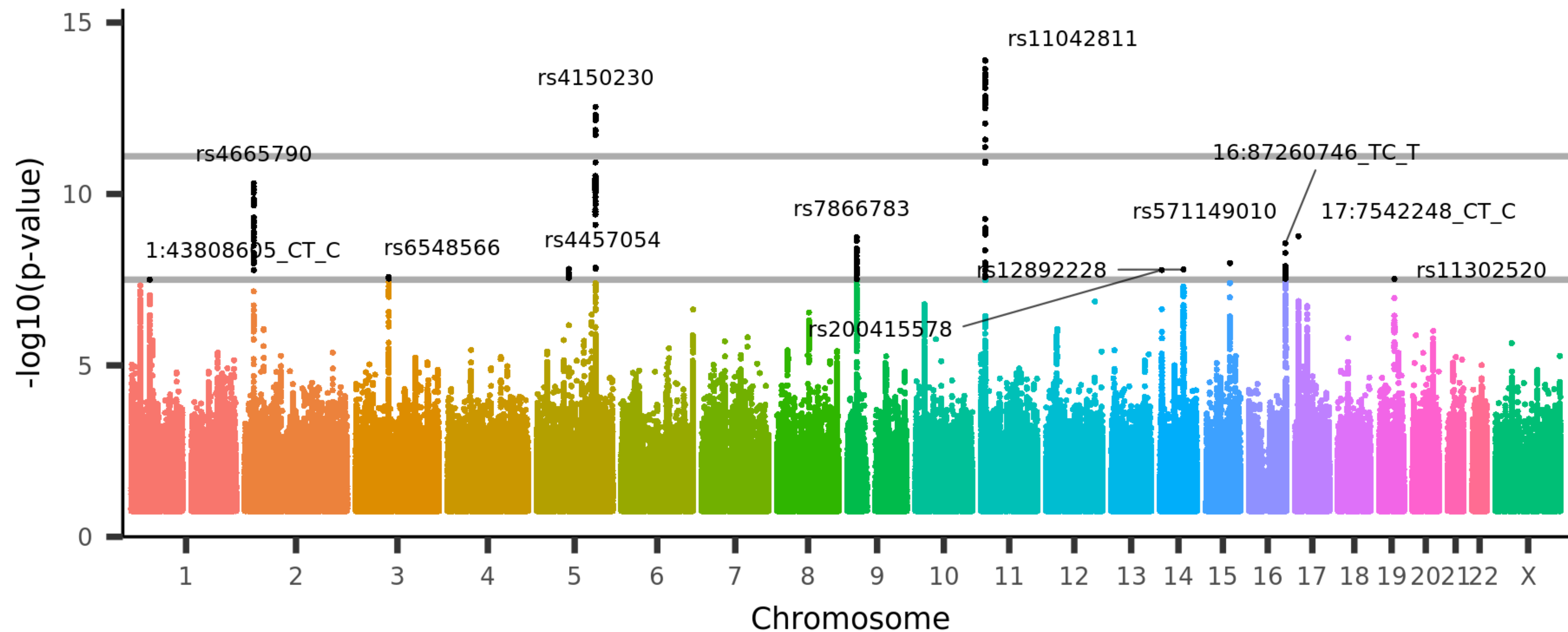

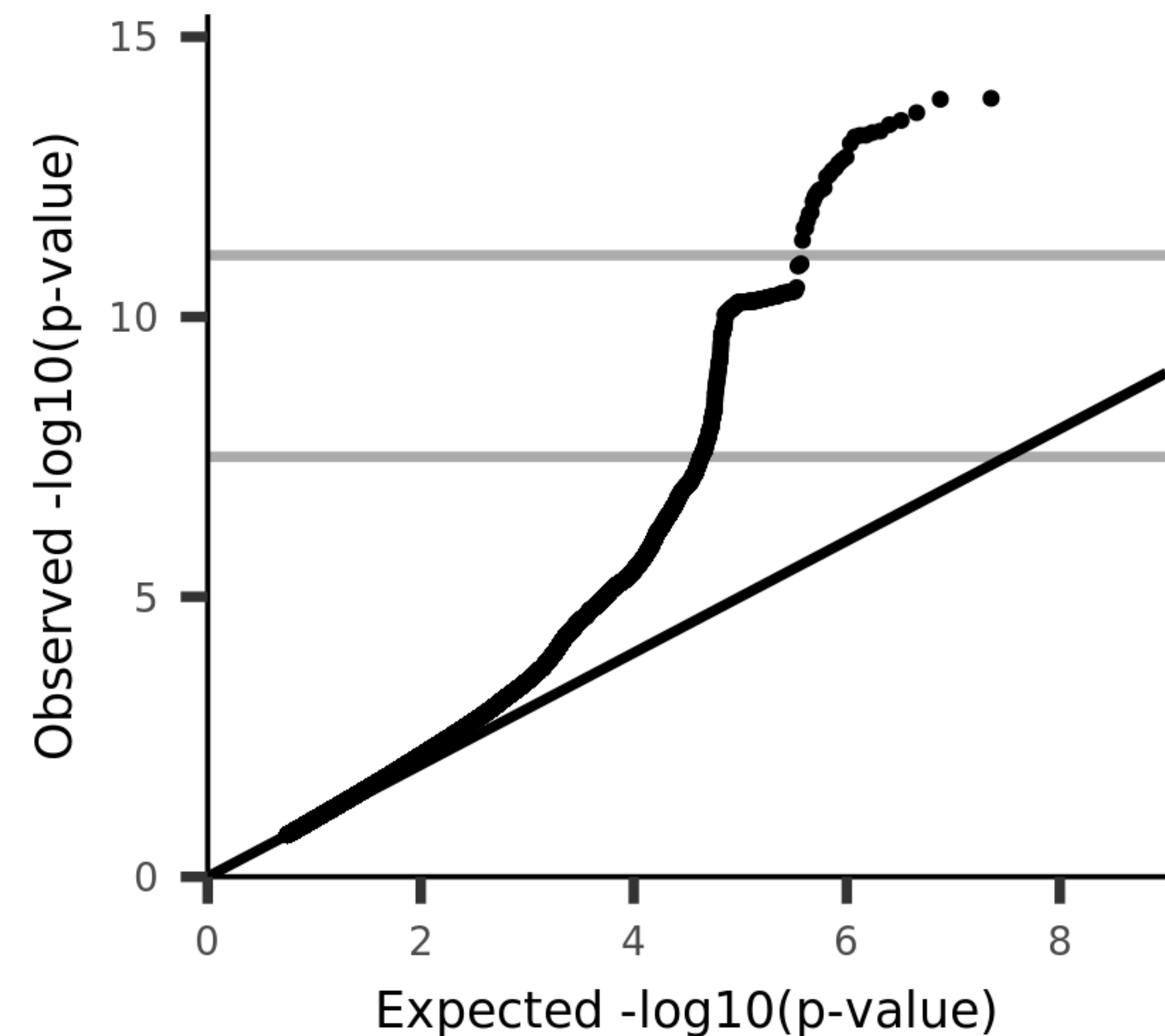

UKB_ID 25171, (IDP_dMRI_TBSS_MO_Posterior_limb_of_internal_capsule_L)
Mean MO (diffusion tensor mode) in posterior limb of internal capsule (left) on FA (fractional anisotropy) skeleton (from dMRI data)