V1554



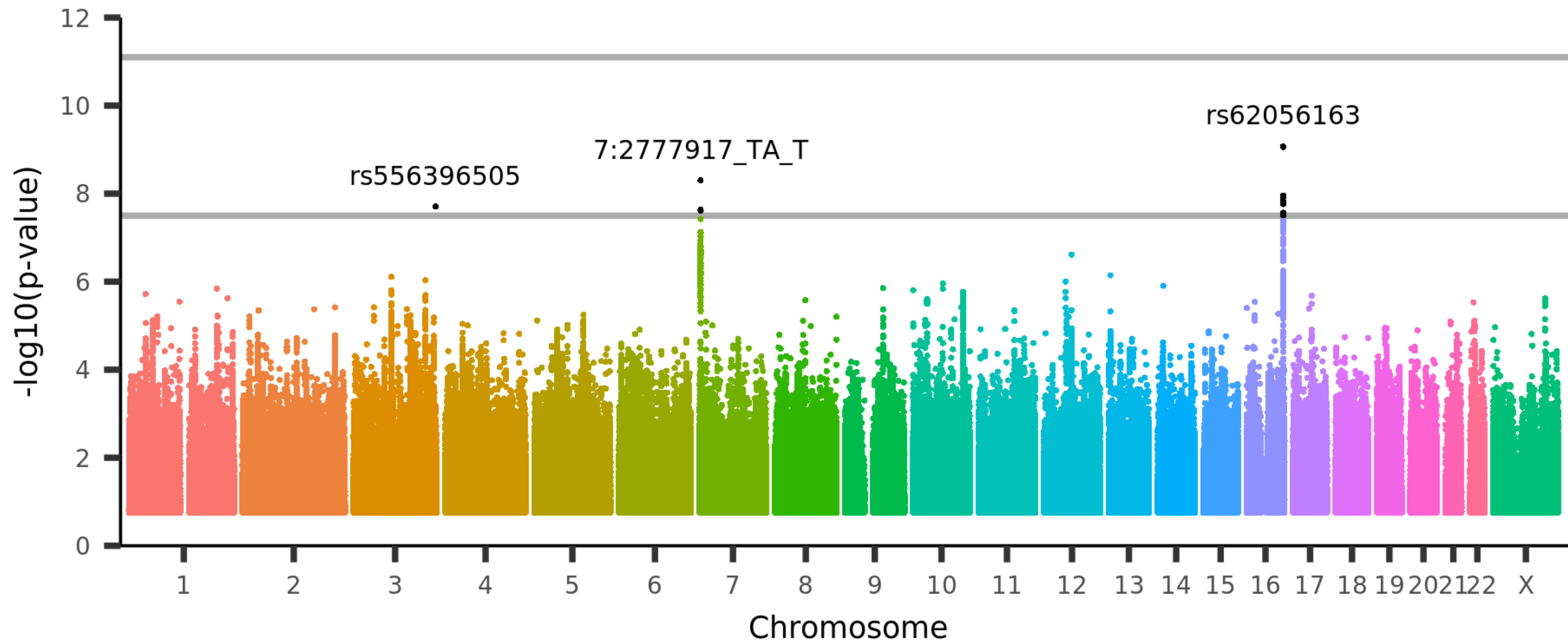

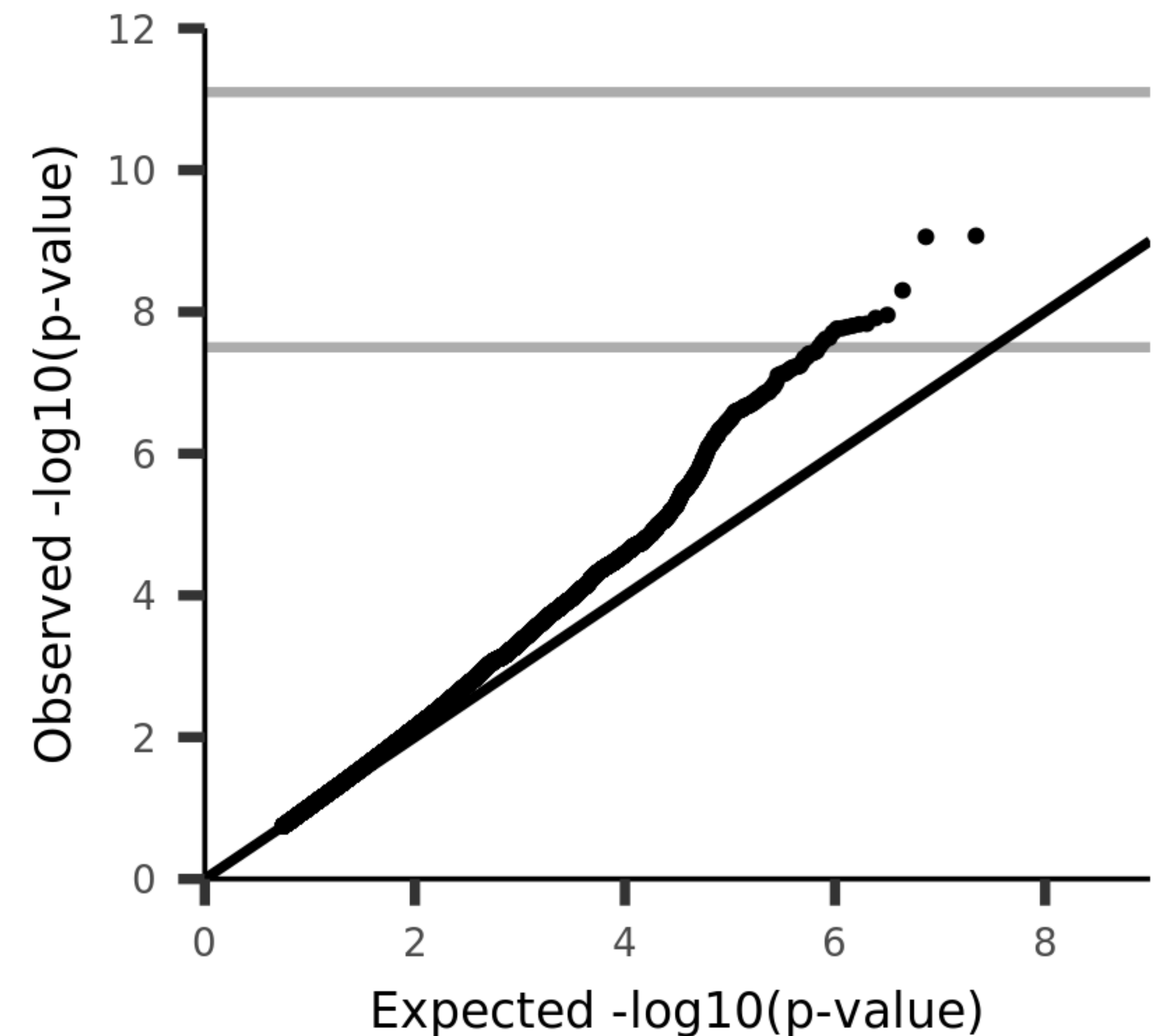

UKB_ID 25179, (IDP_dMRI_TBSS_MO_Posterior_corona_radiata_L)

Mean MO (diffusion tensor mode) in posterior corona radiata (left) on FA (fractional anisotropy) skeleton (from dMRI data)