V1556



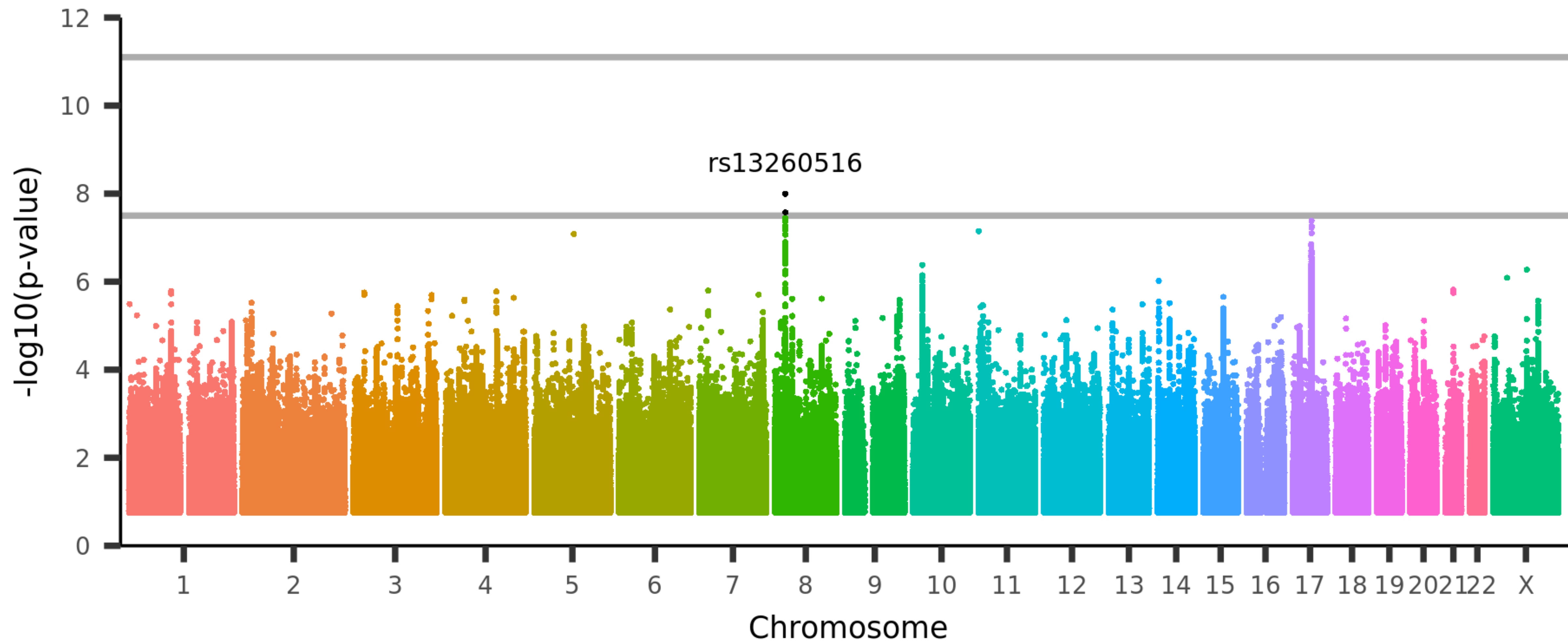

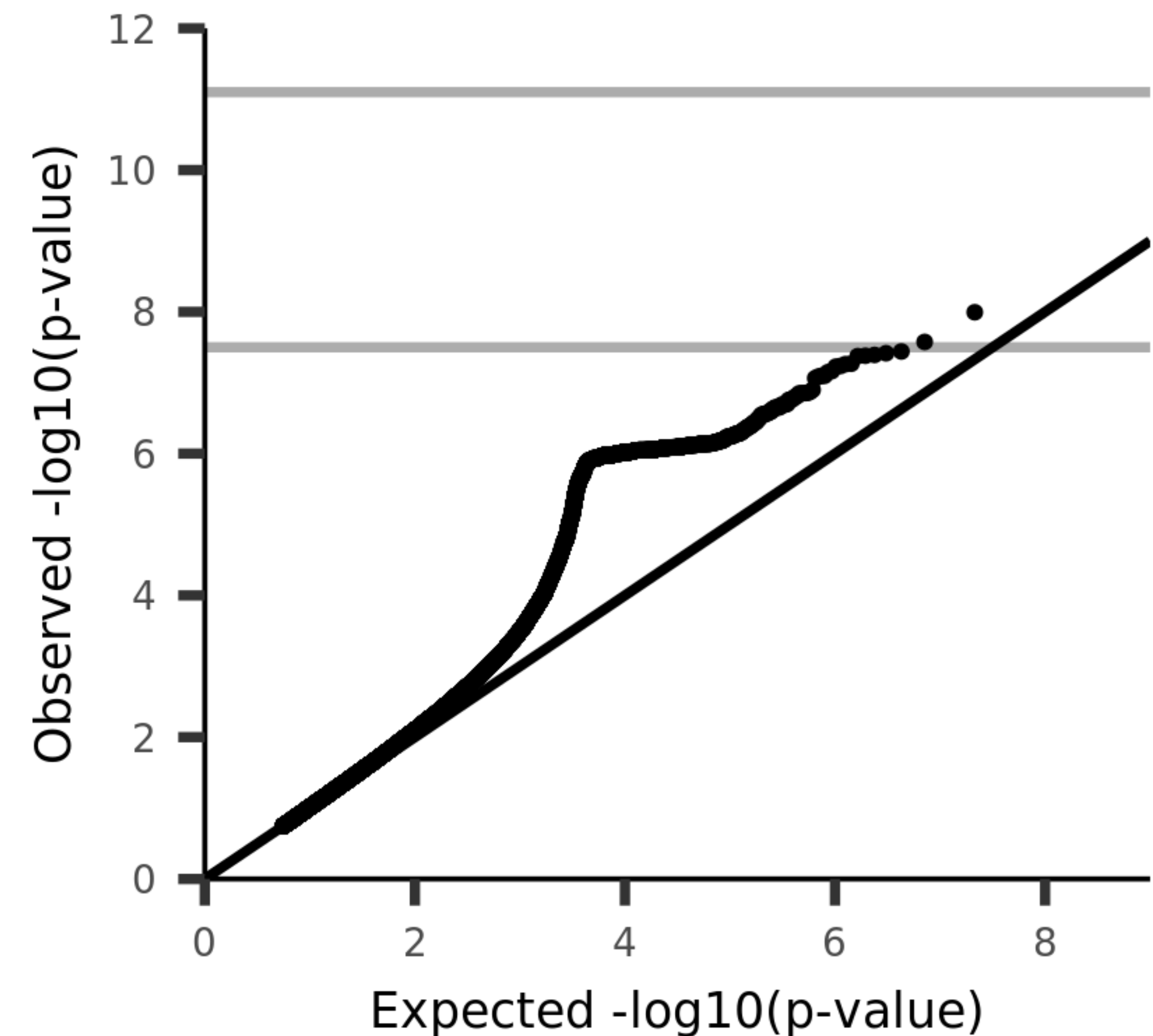

UKB_ID 25181, (IDP_dMRI_TBSS_MO_Posterior_thalamic_radiation_L)

Mean MO (diffusion tensor mode) in posterior thalamic radiation (left) on FA (fractional anisotropy) skeleton (from dMRI data)