V1570



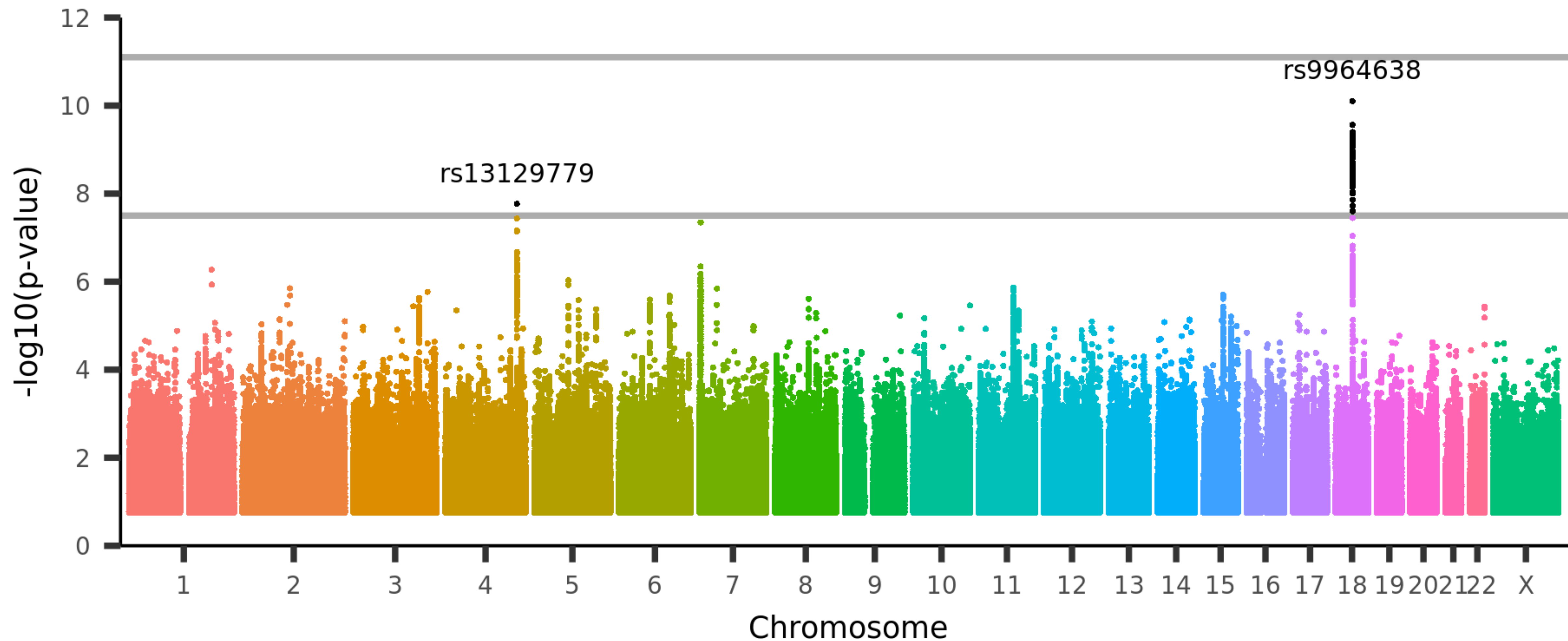

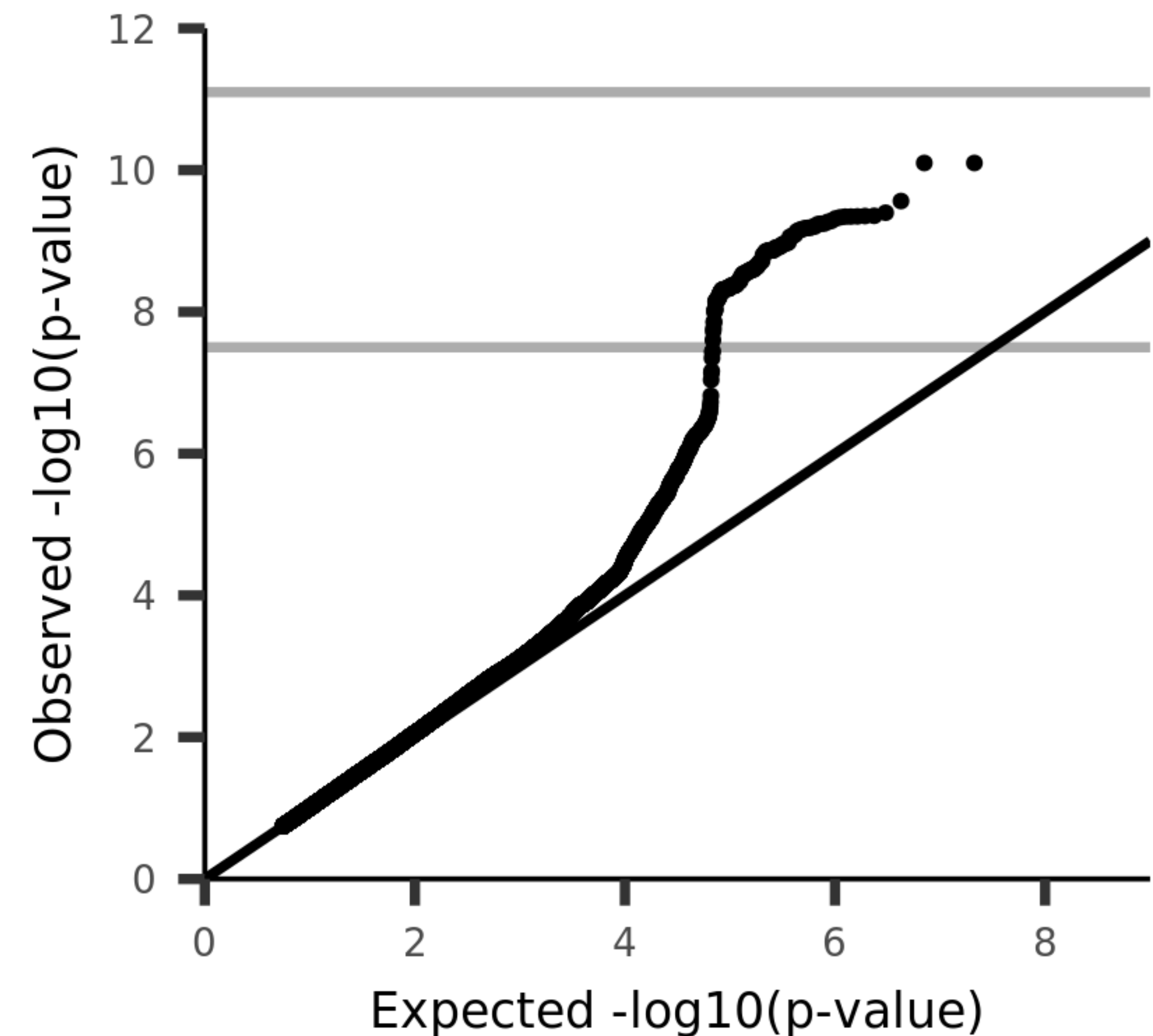

UKB_ID 25195, (IDP_dMRI_TBSS_MO_Superior_fronto-occipital_fasciculus_L)

Mean MO (diffusion tensor mode) in superior fronto-occipital fasciculus (left) on FA (fractional anisotropy) skeleton (from dMRI data)