V1587



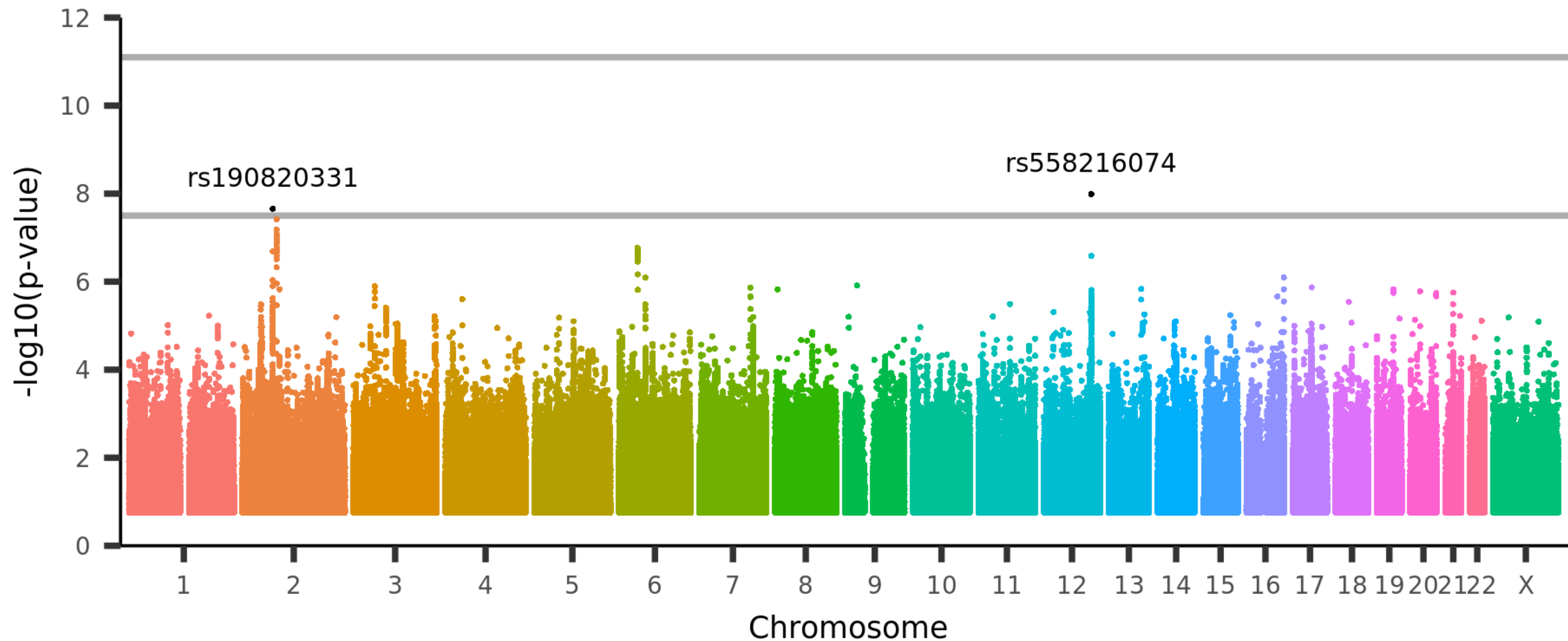

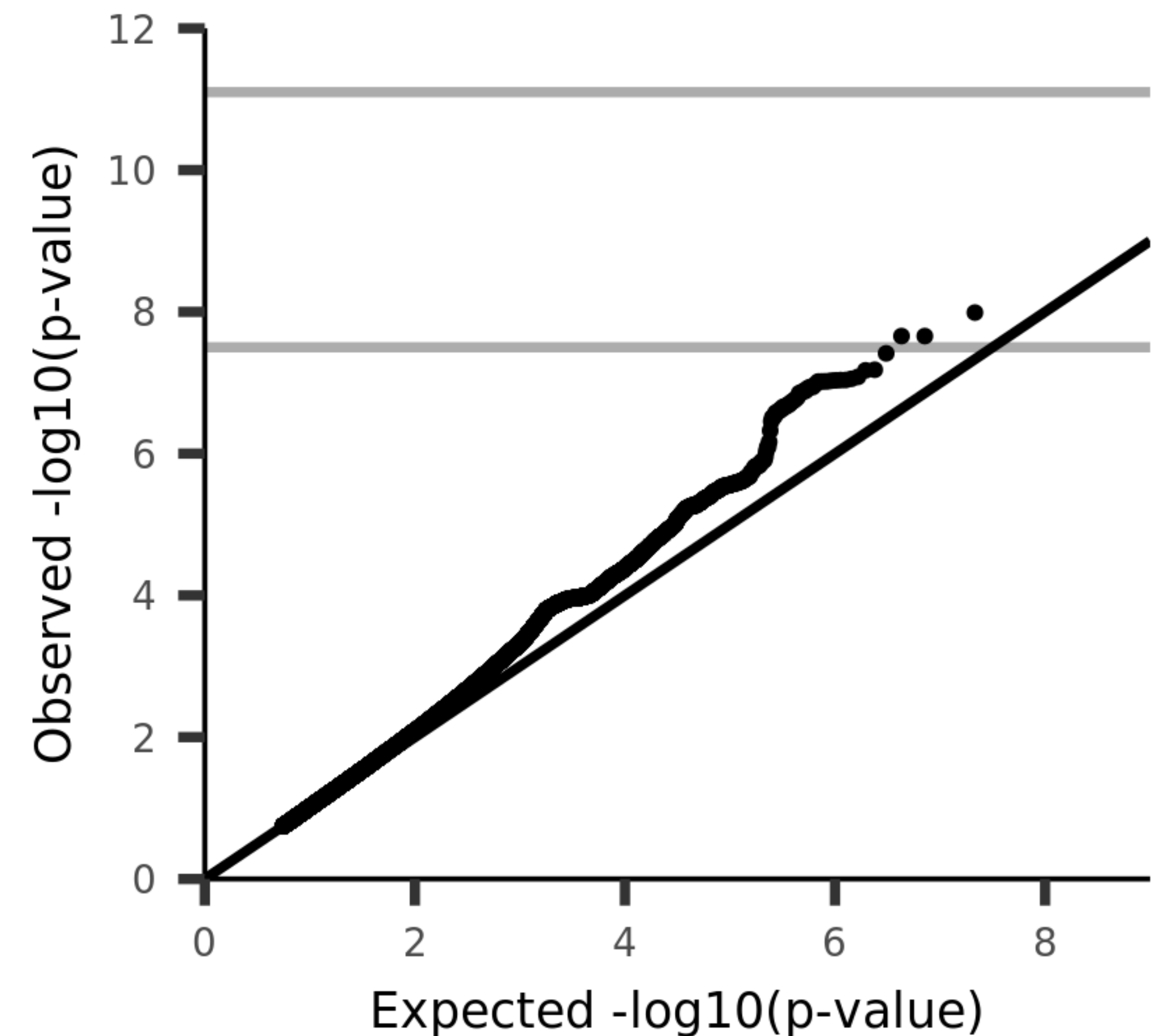

UKB_ID 25554, (IDP_dMRI_ProbtrackX_MO_ifo_I)

Weighted-mean MO (diffusion tensor mode) in tract left inferior fronto-occipital fasciculus (from dMRI data)