V1588



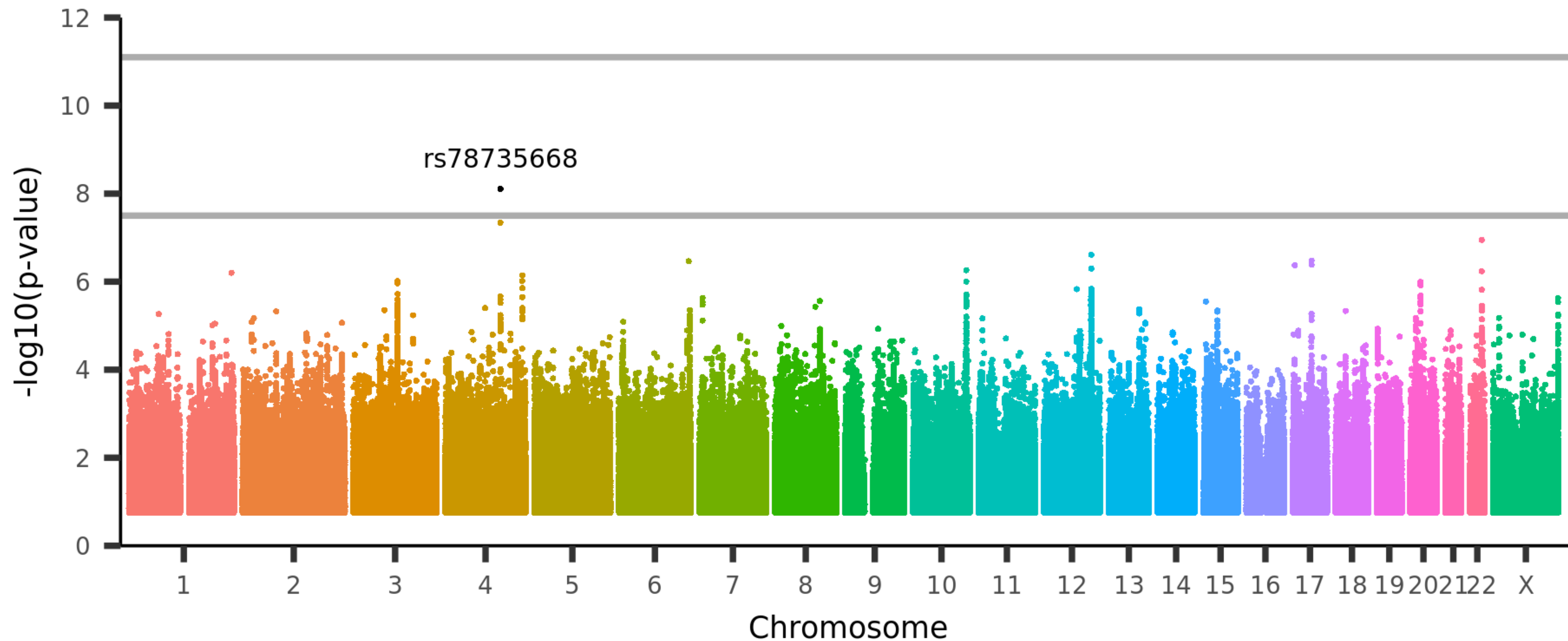

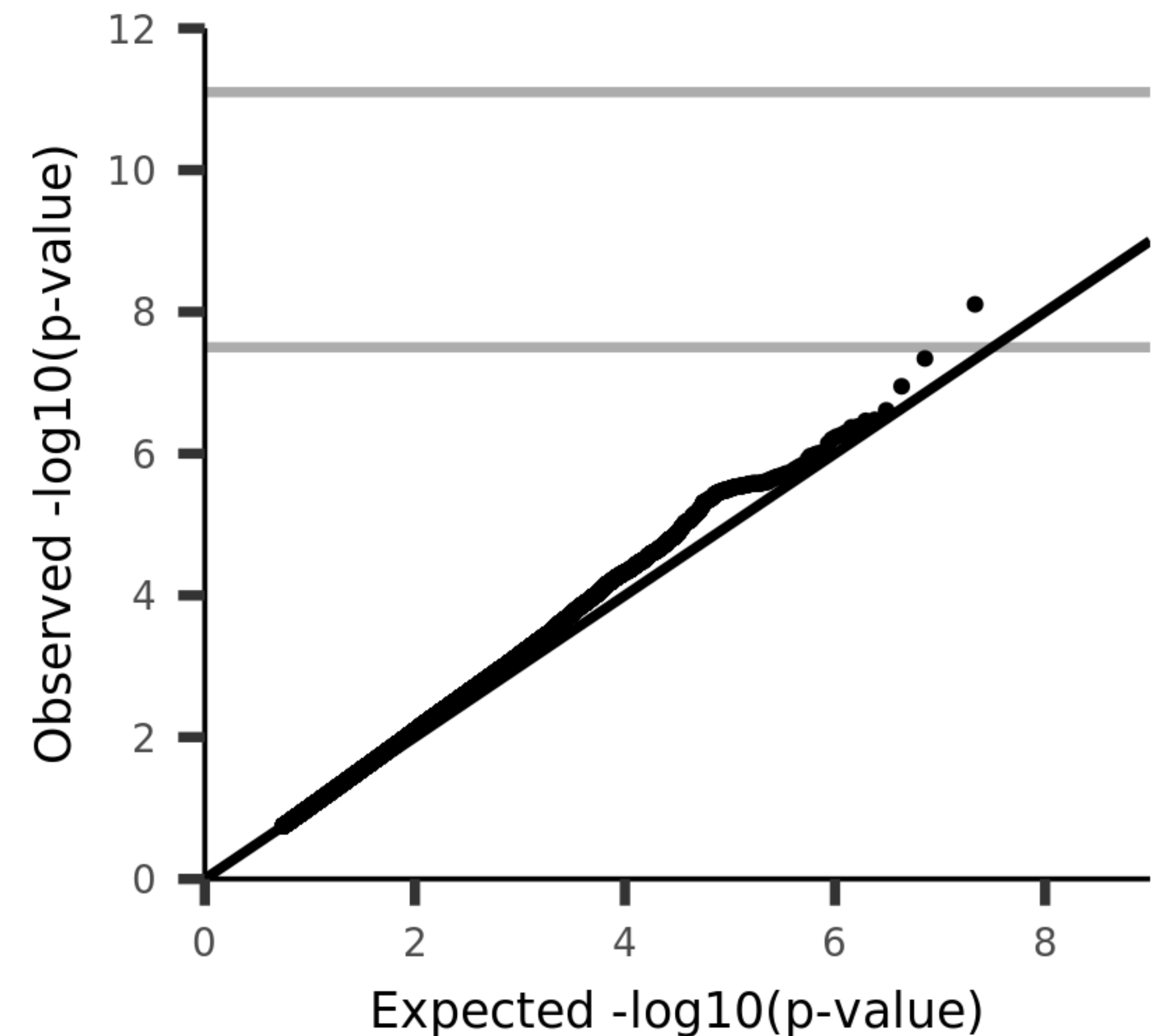

UKB_ID 25555, (IDP_dMRI_ProbtrackX_MO_ifo_r)

Weighted-mean MO (diffusion tensor mode) in tract right inferior fronto-occipital fasciculus (from dMRI data)