V1590



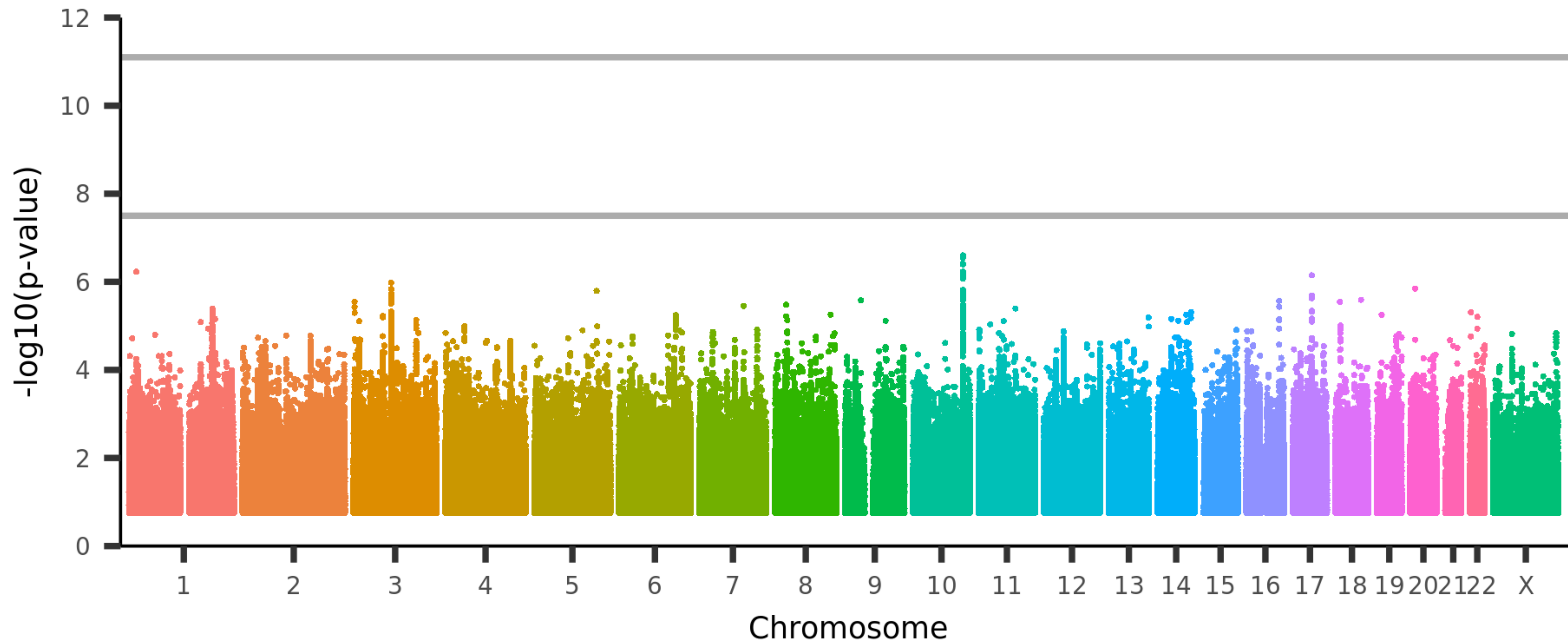

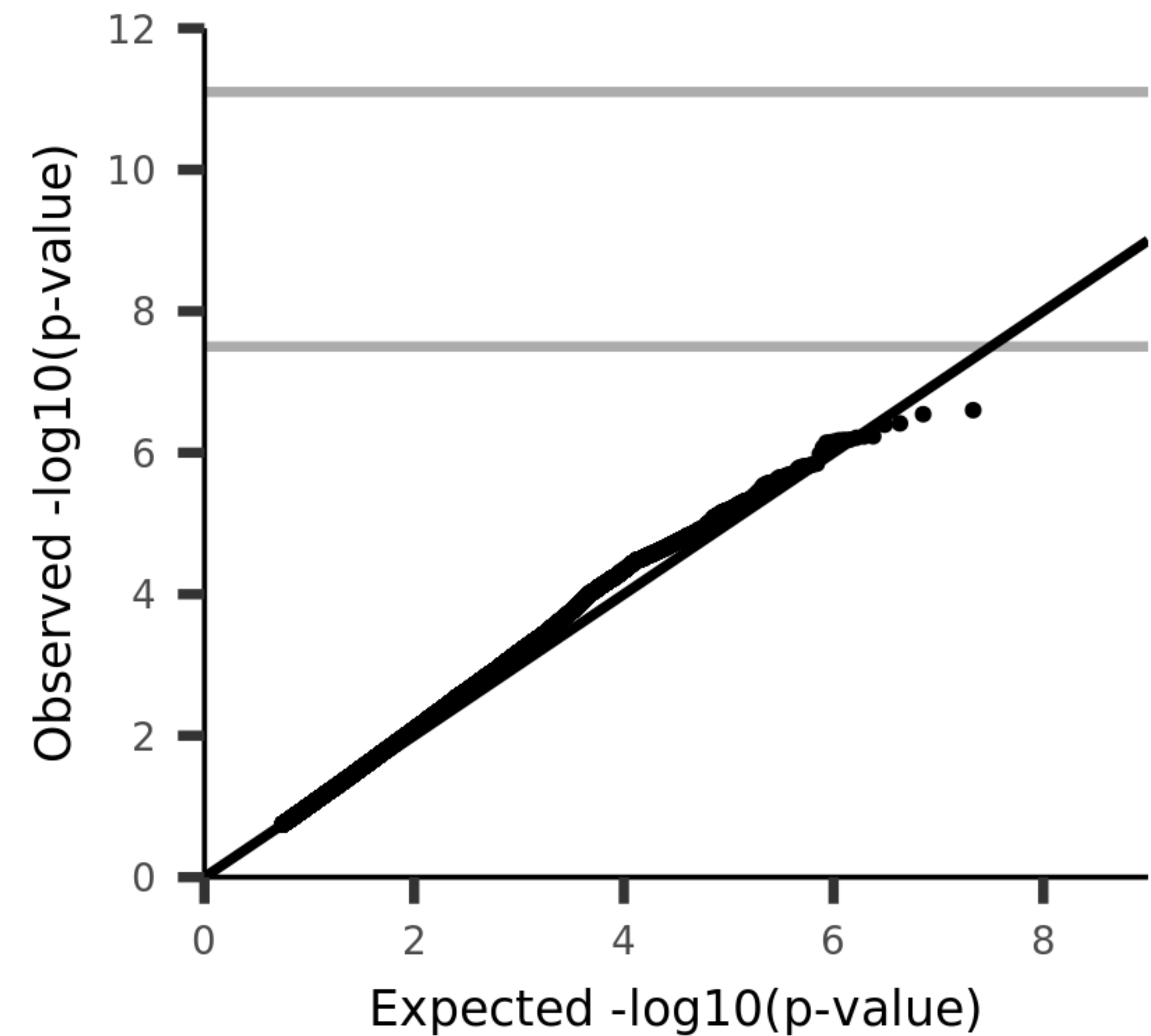

UKB_ID 25557, (IDP_dMRI_ProbtrackX_MO_ilf_r)

Weighted-mean MO (diffusion tensor mode) in tract right inferior longitudinal fasciculus (from dMRI data)