V1592



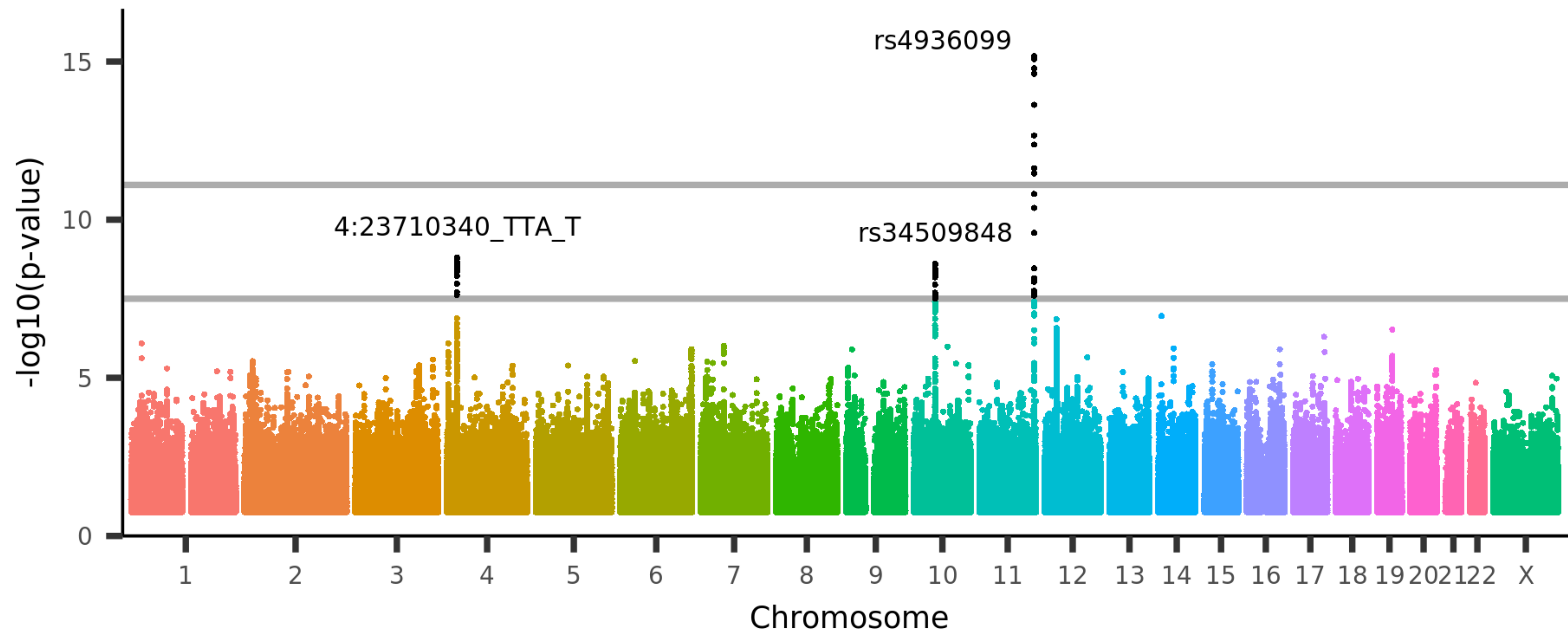

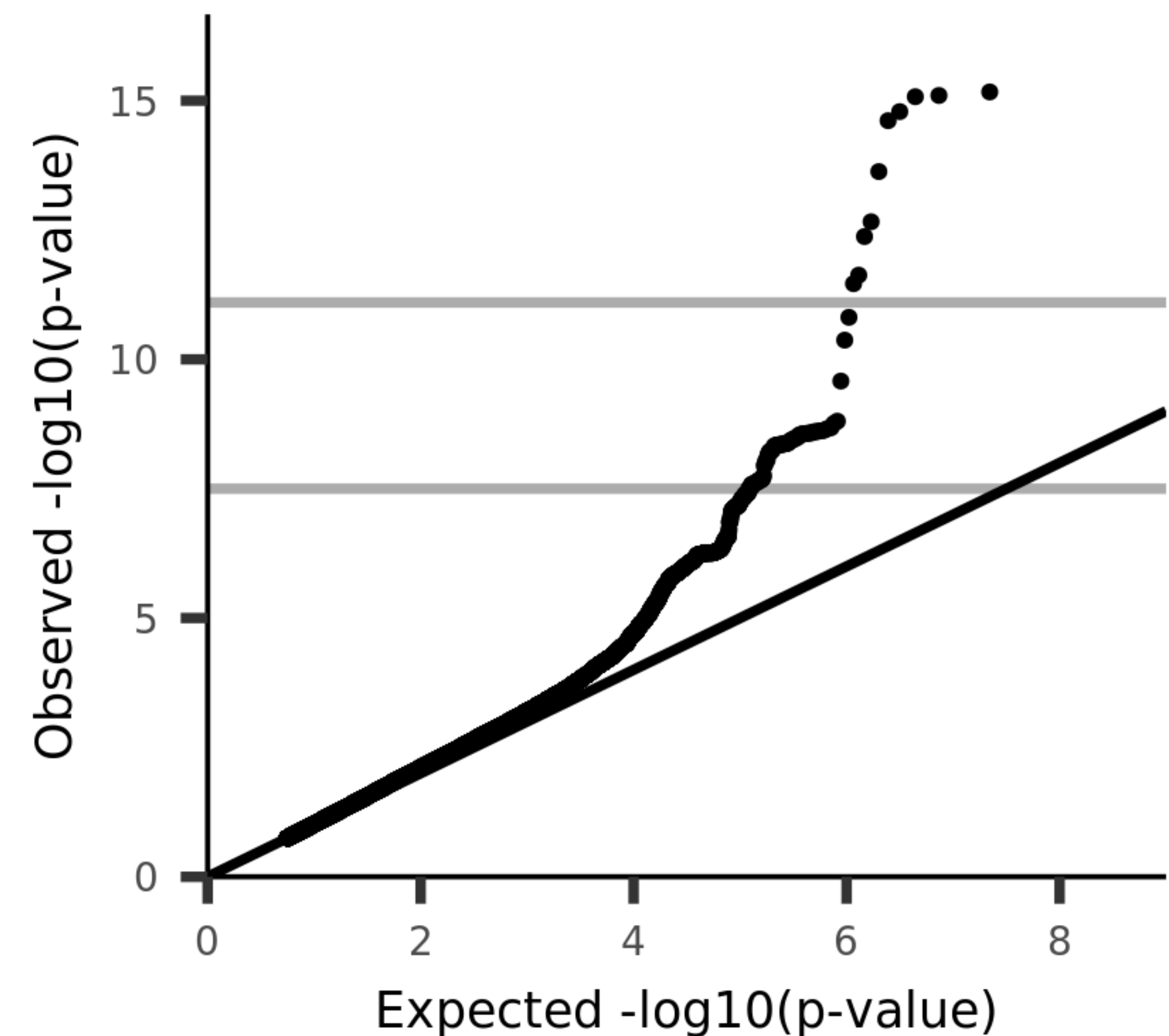

UKB_ID 25559, (IDP_dMRI_ProbtrackX_MO_ml_I)
Weighted-mean MO (diffusion tensor mode) in tract left medial lemniscus (from dMRI data)