V1596



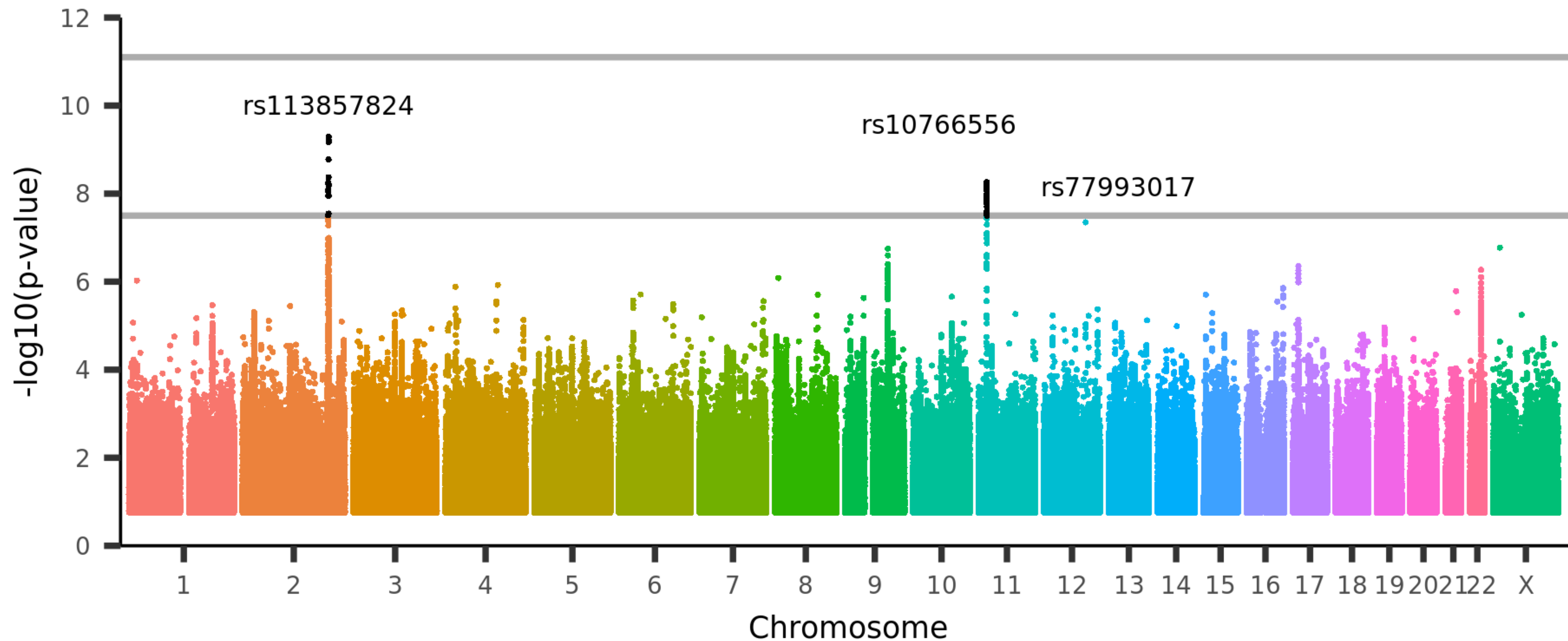

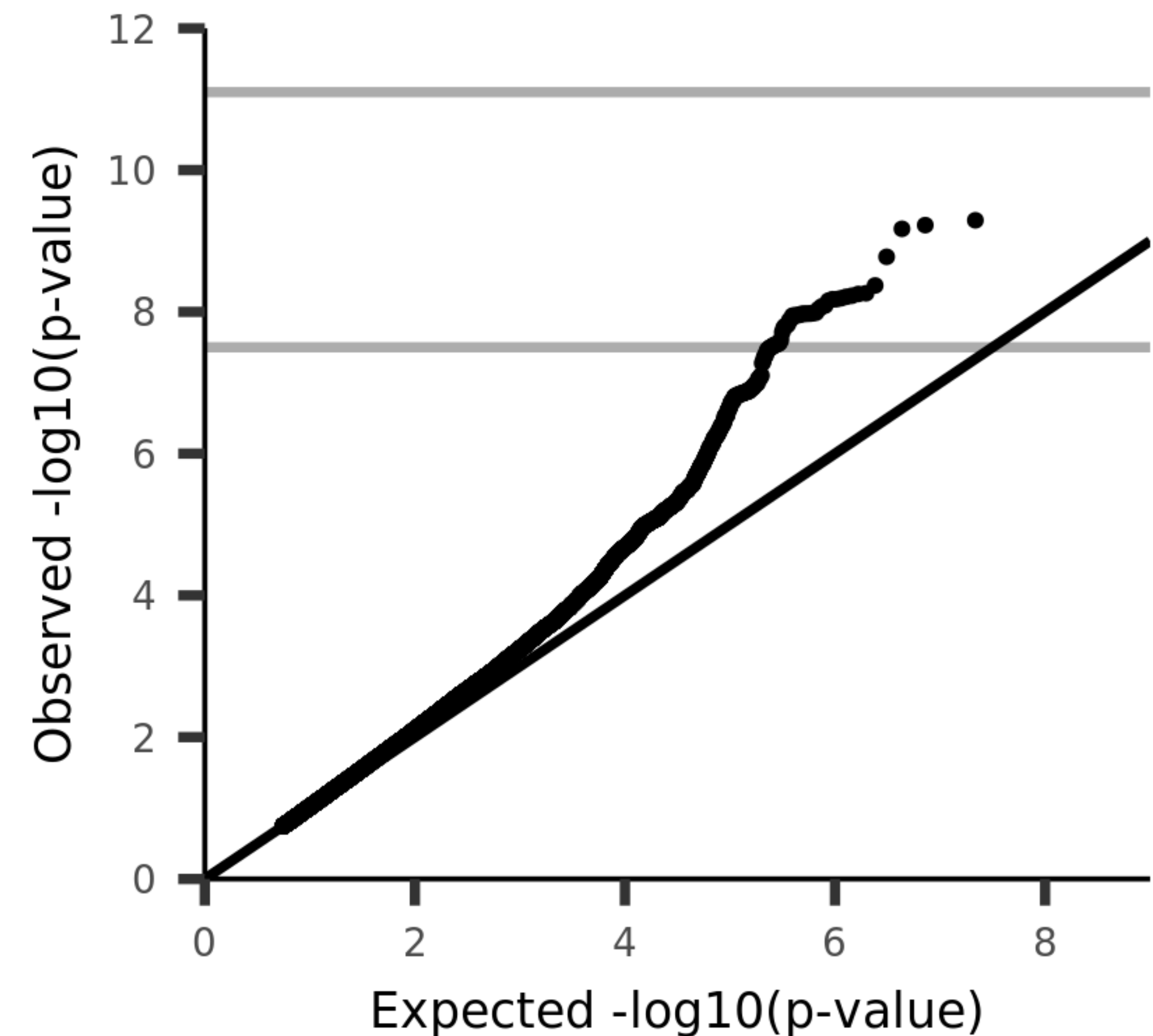

UKB_ID 25563, (IDP_dMRI_ProbtrackX_MO_slf_I)

Weighted-mean MO (diffusion tensor mode) in tract left superior longitudinal fasciculus (from dMRI data)