V1601



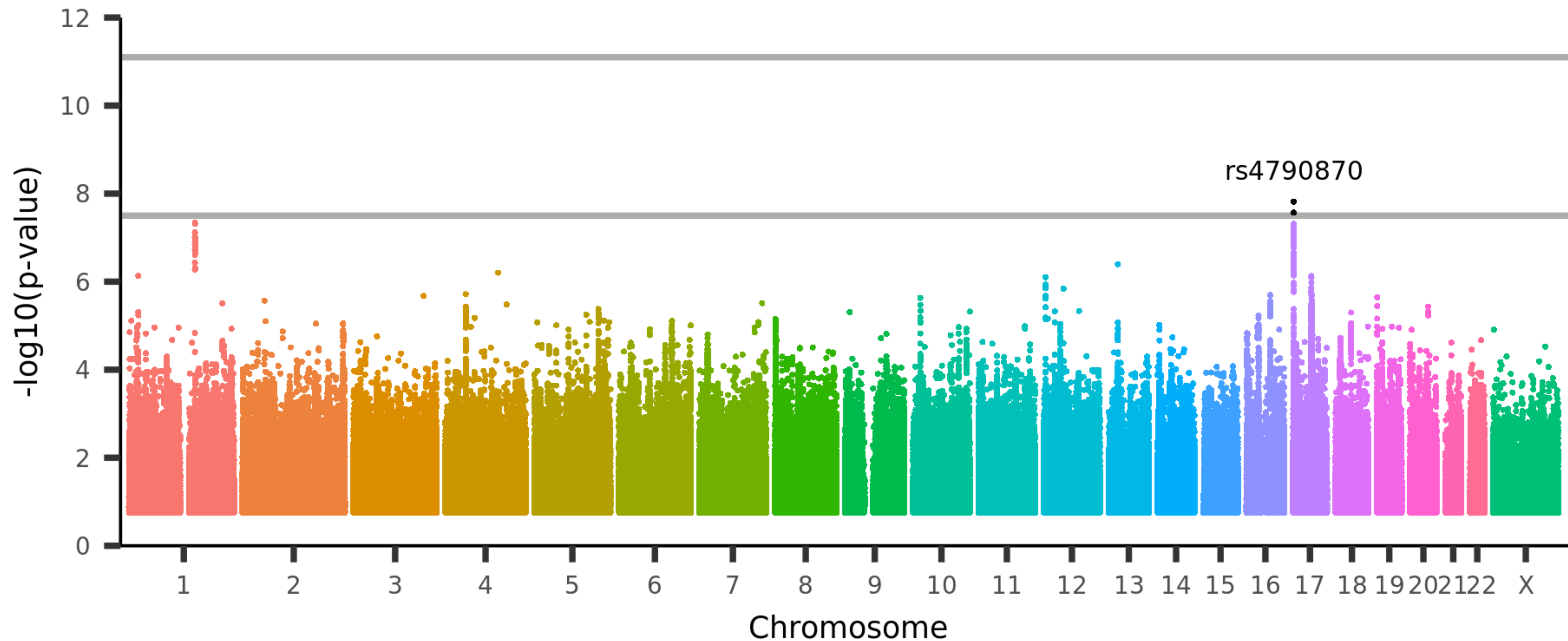

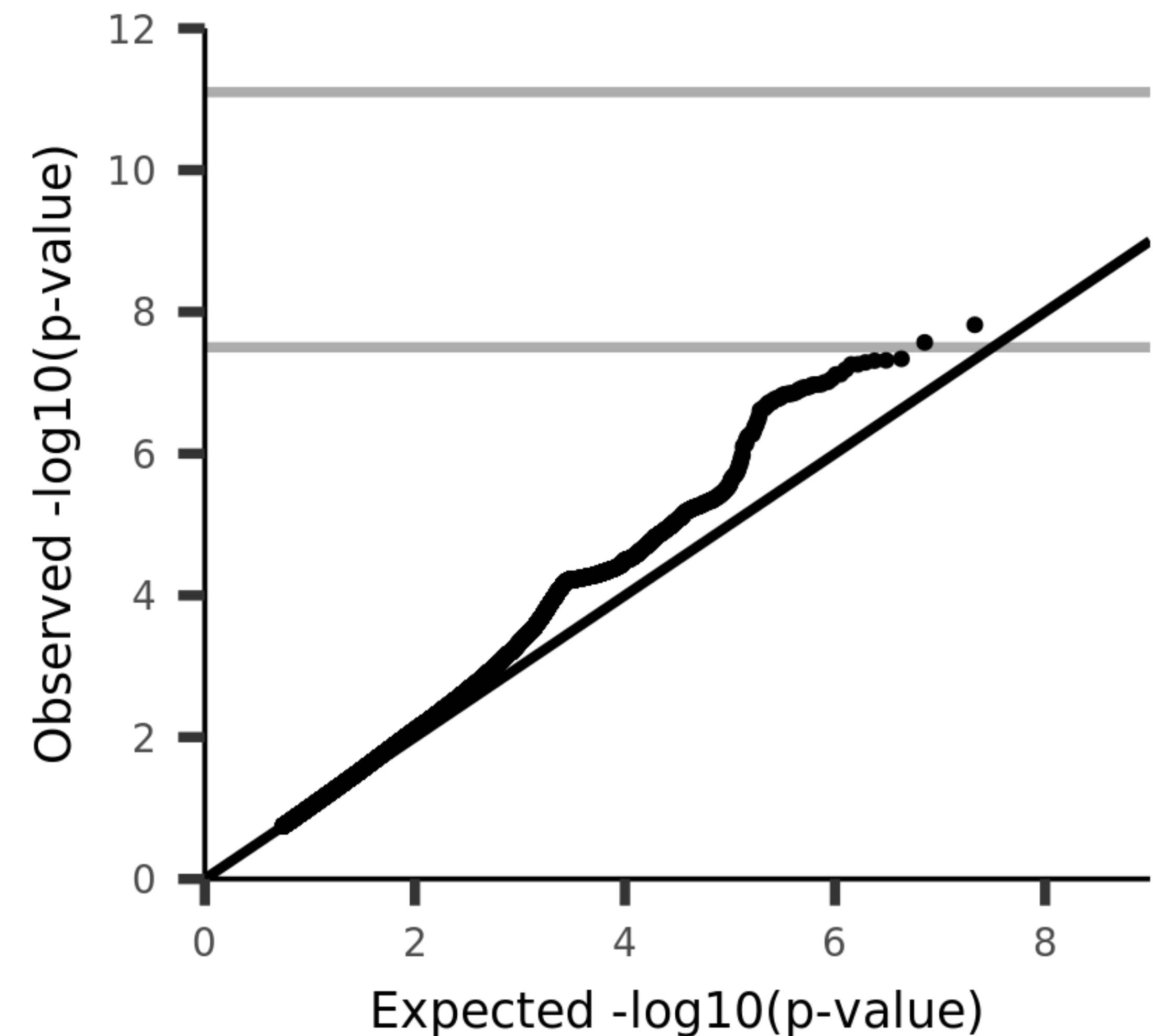

UKB_ID 25568, (IDP_dMRI_ProbtrackX_MO_unc_r)
Weighted-mean MO (diffusion tensor mode) in tract right uncinate fasciculus (from dMRI data)