V1611



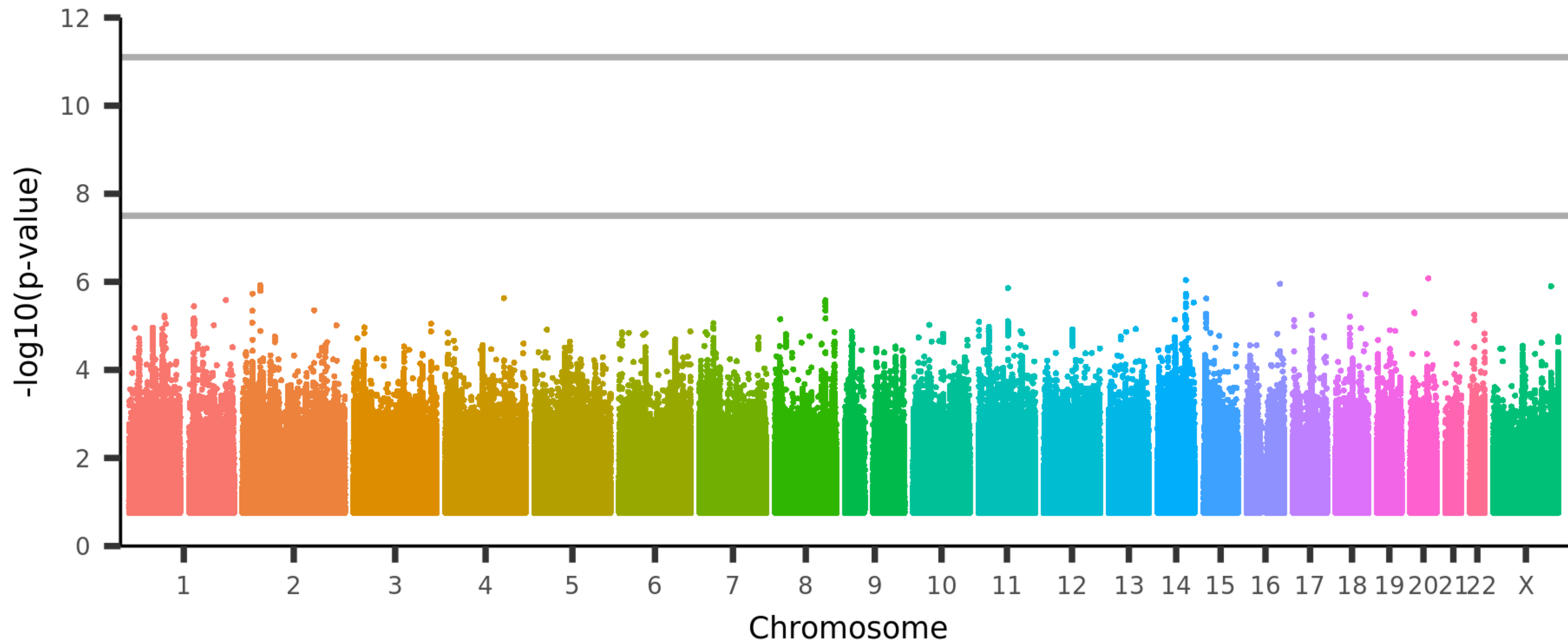

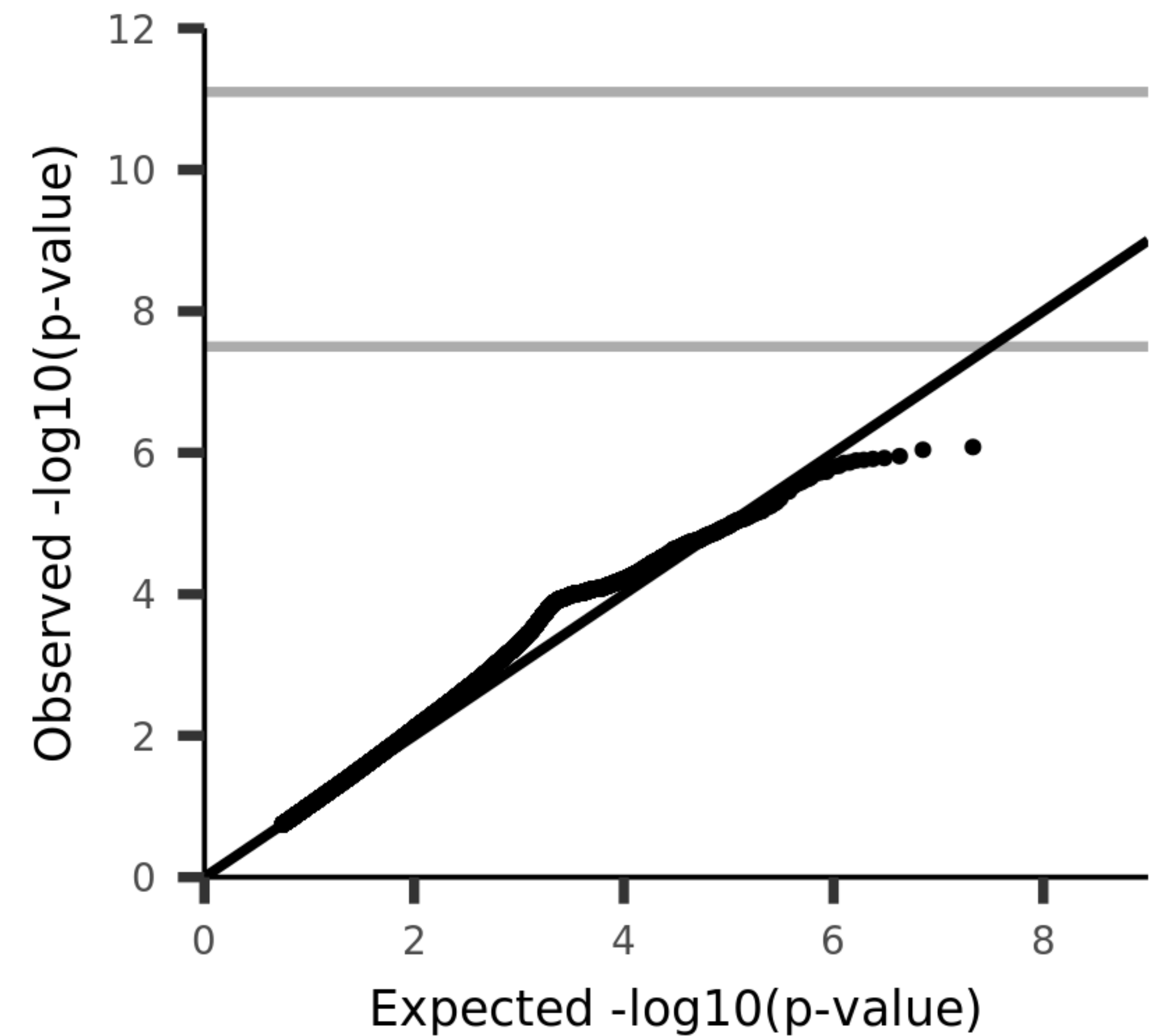

UKB_ID 25113, (IDP_dMRI_TBSS_MD_Medial_lemniscus_L)

Mean MD (mean diffusivity) in medial lemniscus (left) on FA (fractional anisotropy) skeleton (from dMRI data)