V1644



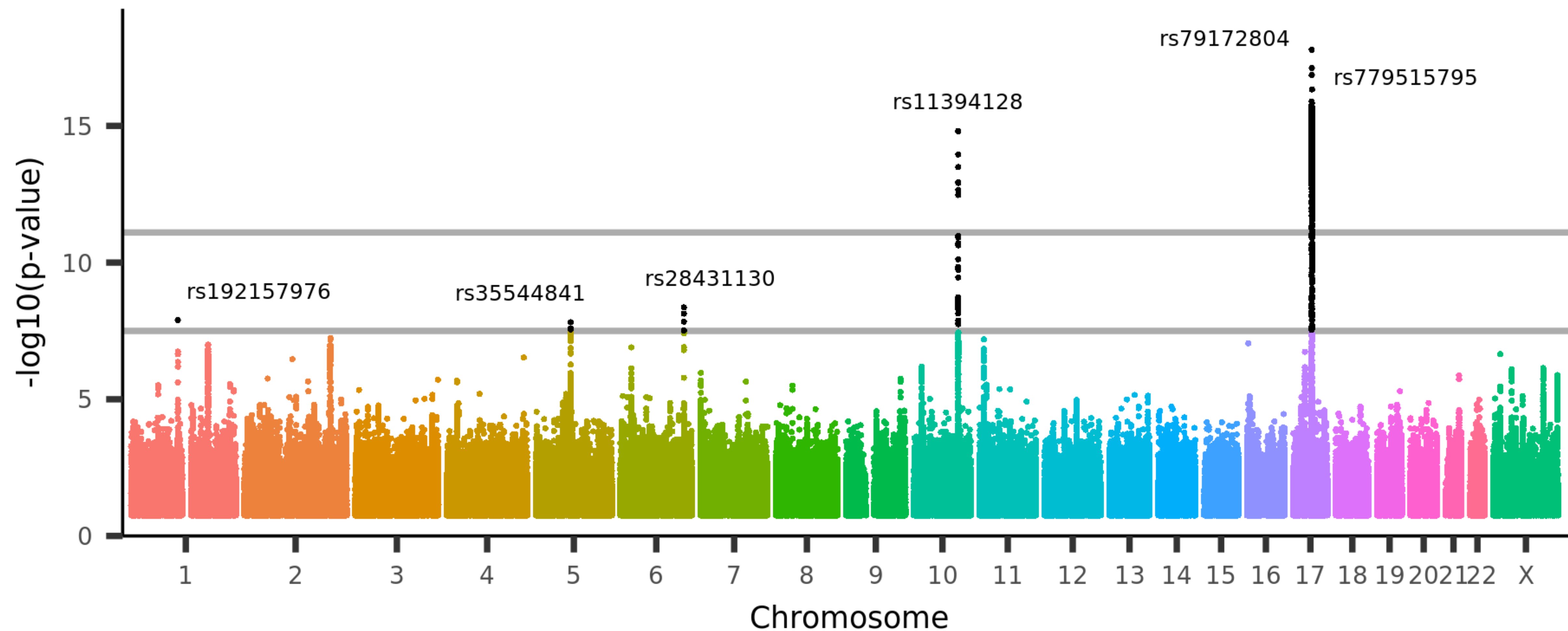

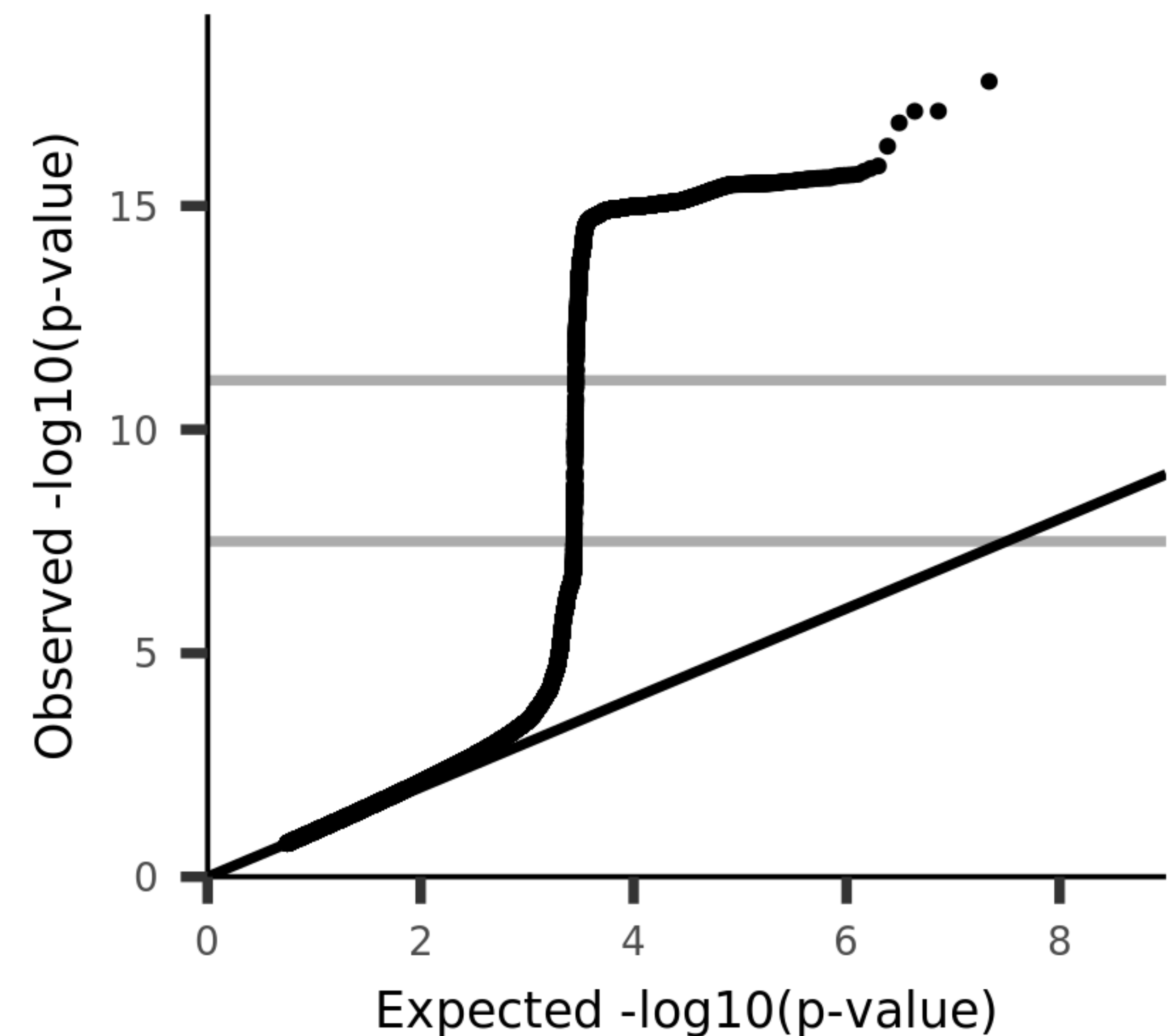

UKB_ID 25146, (IDP_dMRI_TBSS_MD_Superior_fronto-occipital_fasciculus_R)
Mean MD (mean diffusivity) in superior fronto-occipital fasciculus (right) on FA (fractional anisotropy) skeleton (from dMRI data)