V1692



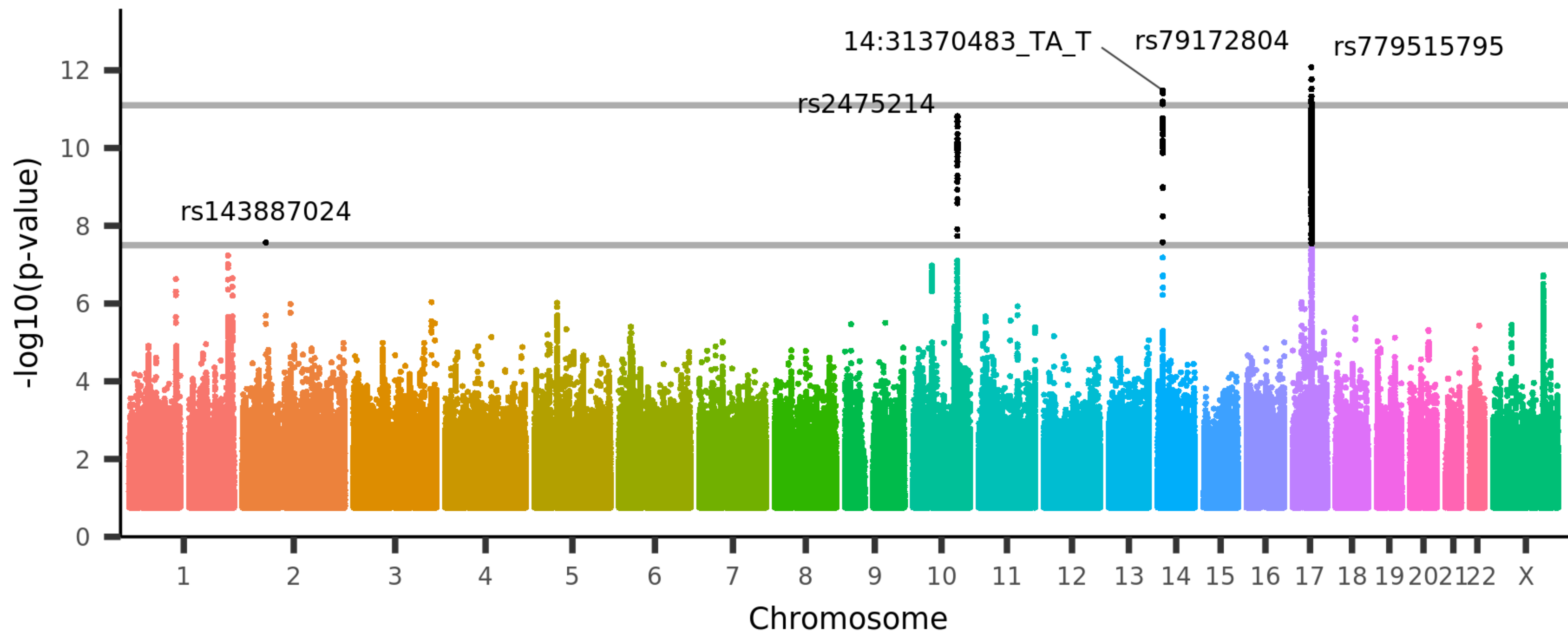

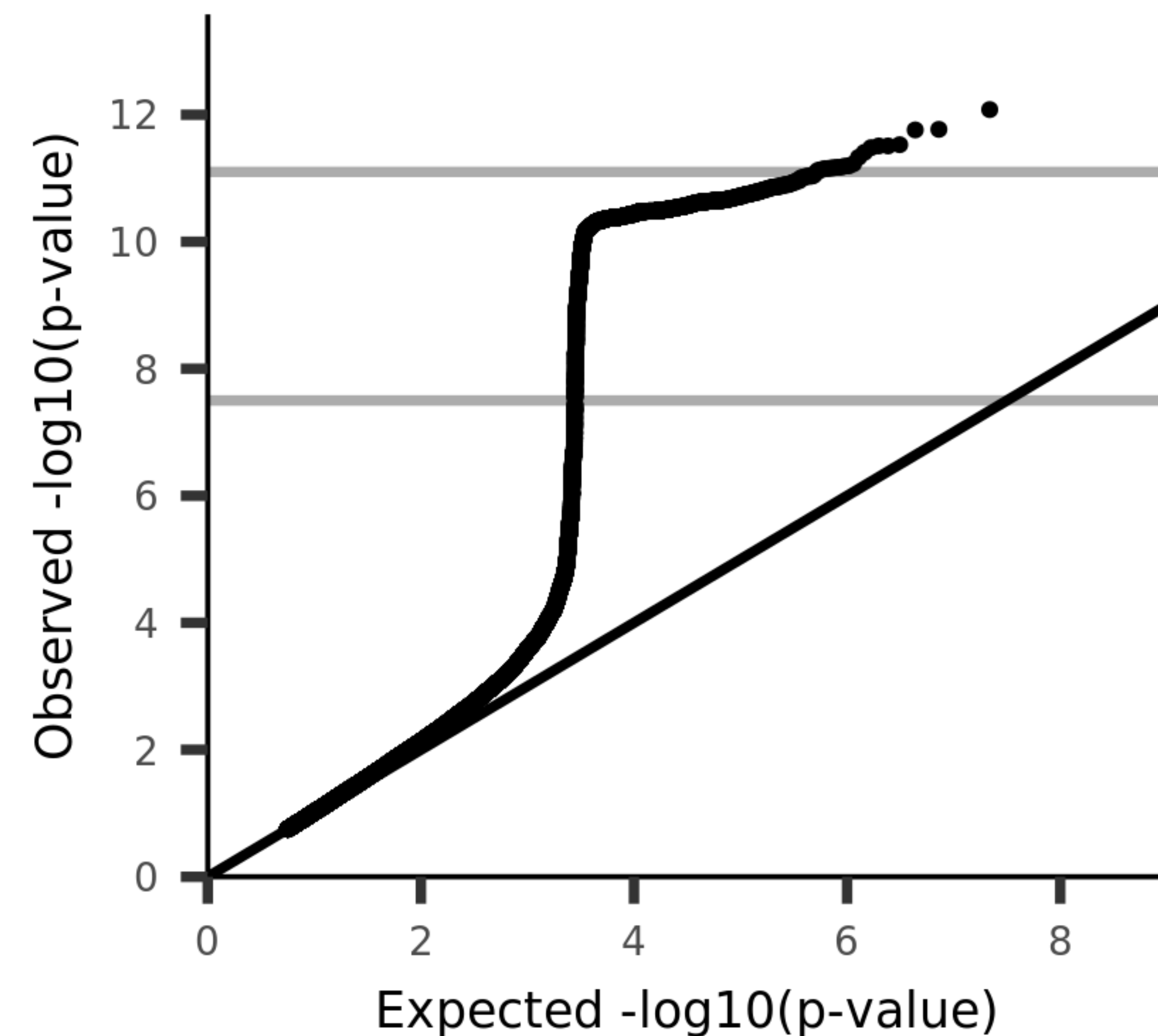

UKB_ID 25242, (IDP_dMRI_TBSS_L1_Superior_fronto-occipital_fasciculus_R)
Mean L1 in superior fronto-occipital fasciculus (right) on FA (fractional anisotropy) skeleton (from dMRI data)