V1807



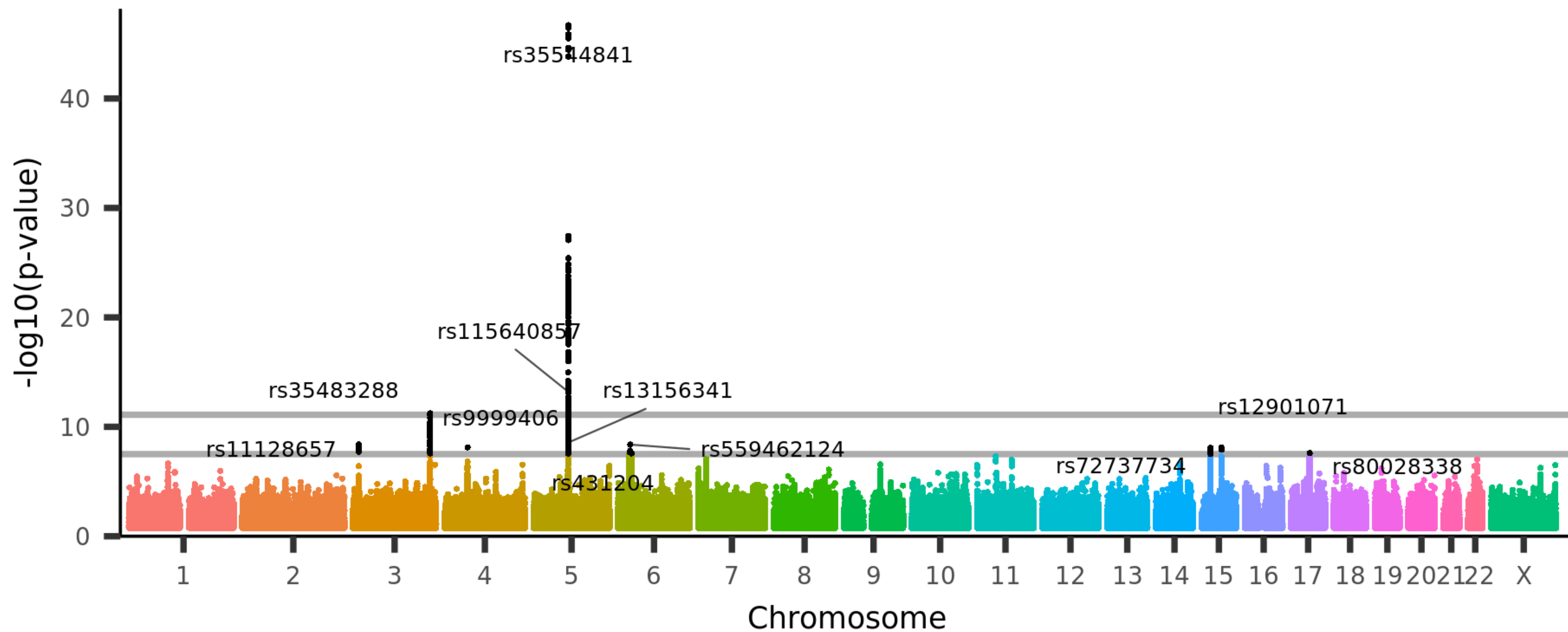

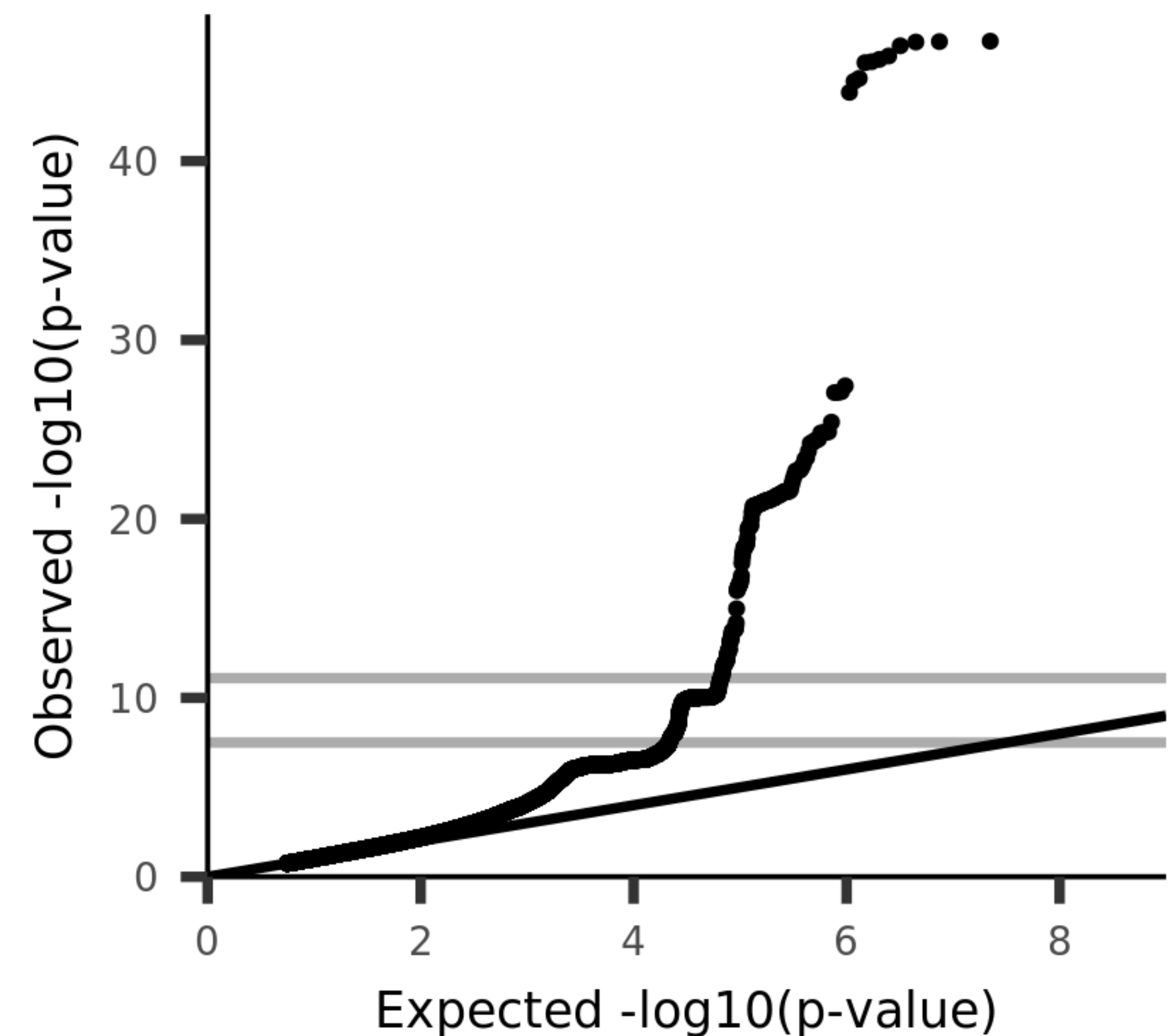

UKB_ID 25528, (IDP_dMRI_ProbtrackX_MD_ifo_r)

Weighted-mean MD (mean diffusivity) in tract right inferior fronto-occipital fasciculus (from dMRI data)