V1834



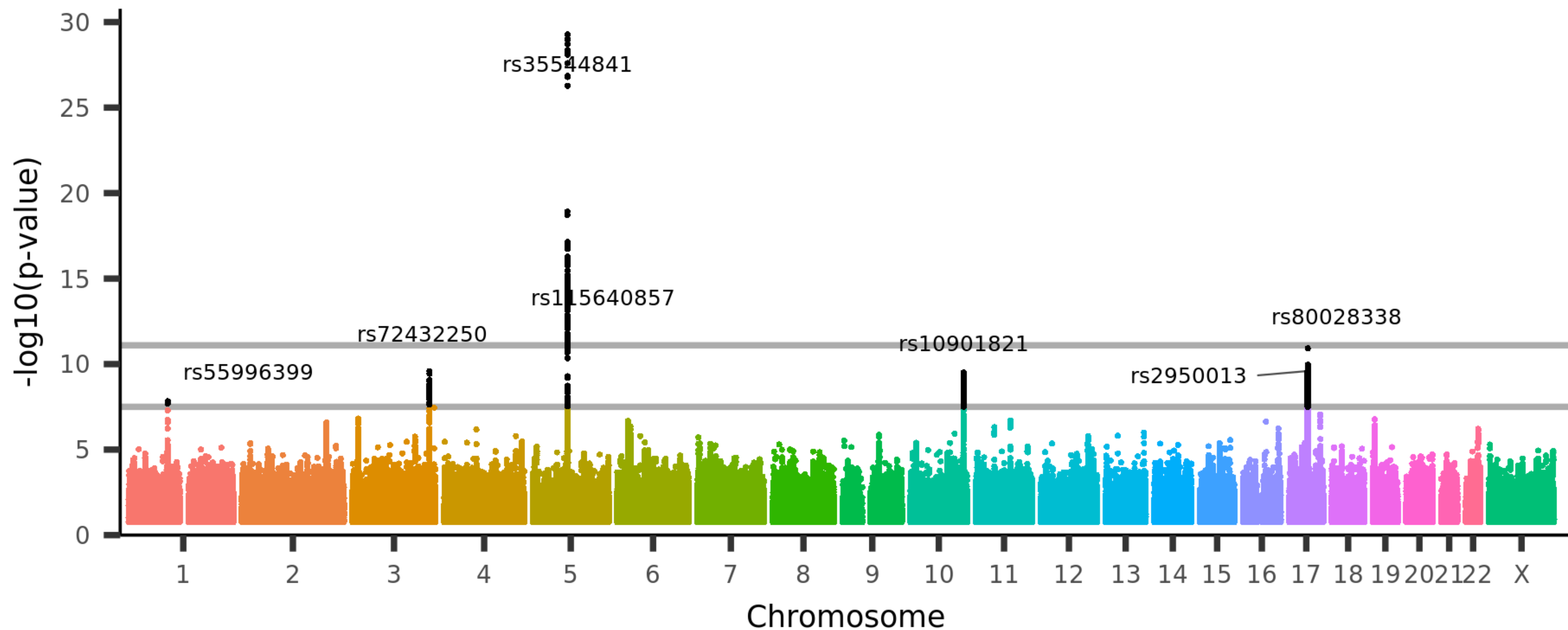

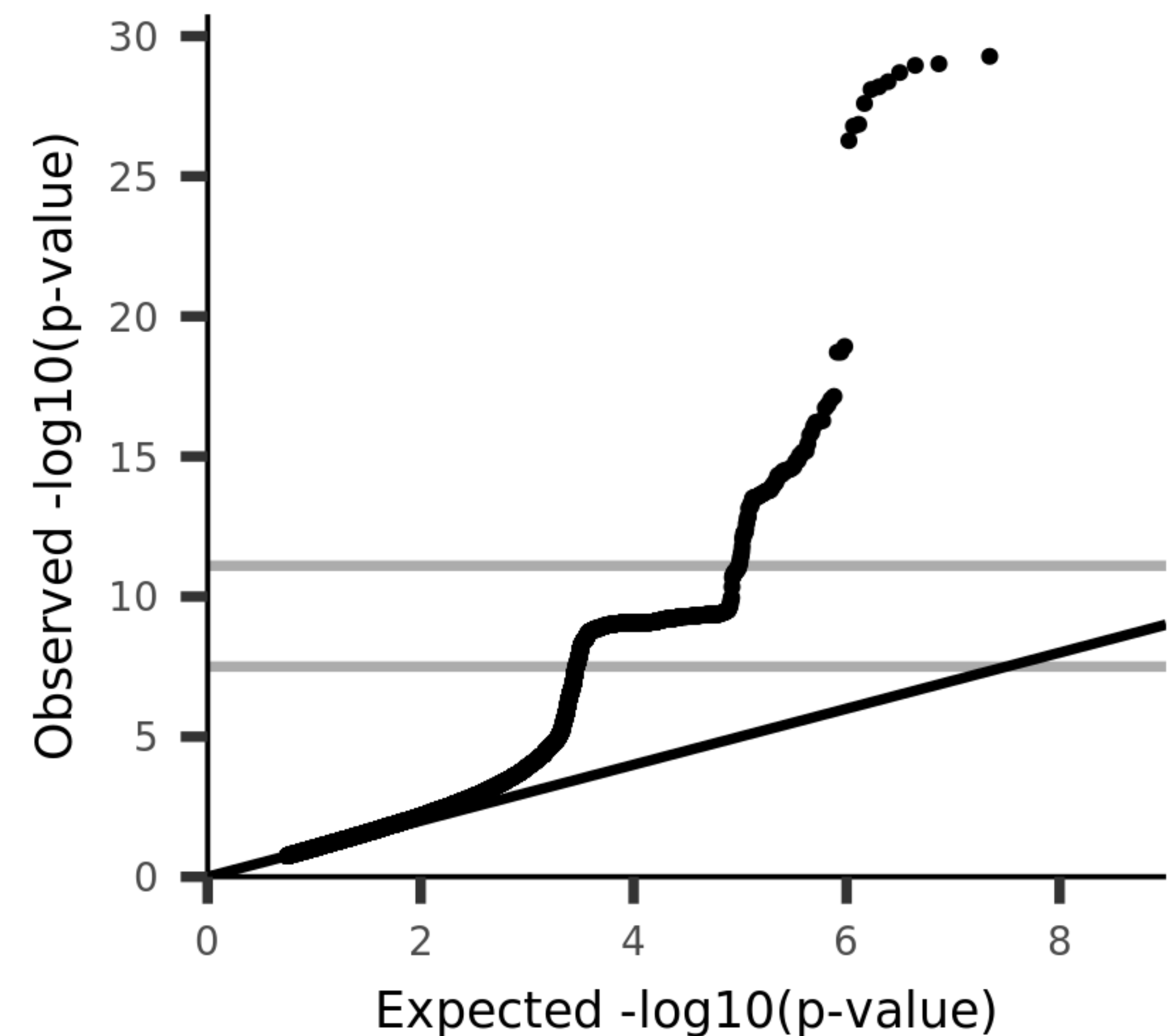

UKB_ID 25582, (IDP_dMRI_ProbtrackX_L1_ifo_r)
Weighted-mean L1 in tract right inferior fronto-occipital fasciculus (from dMRI data)