V1860



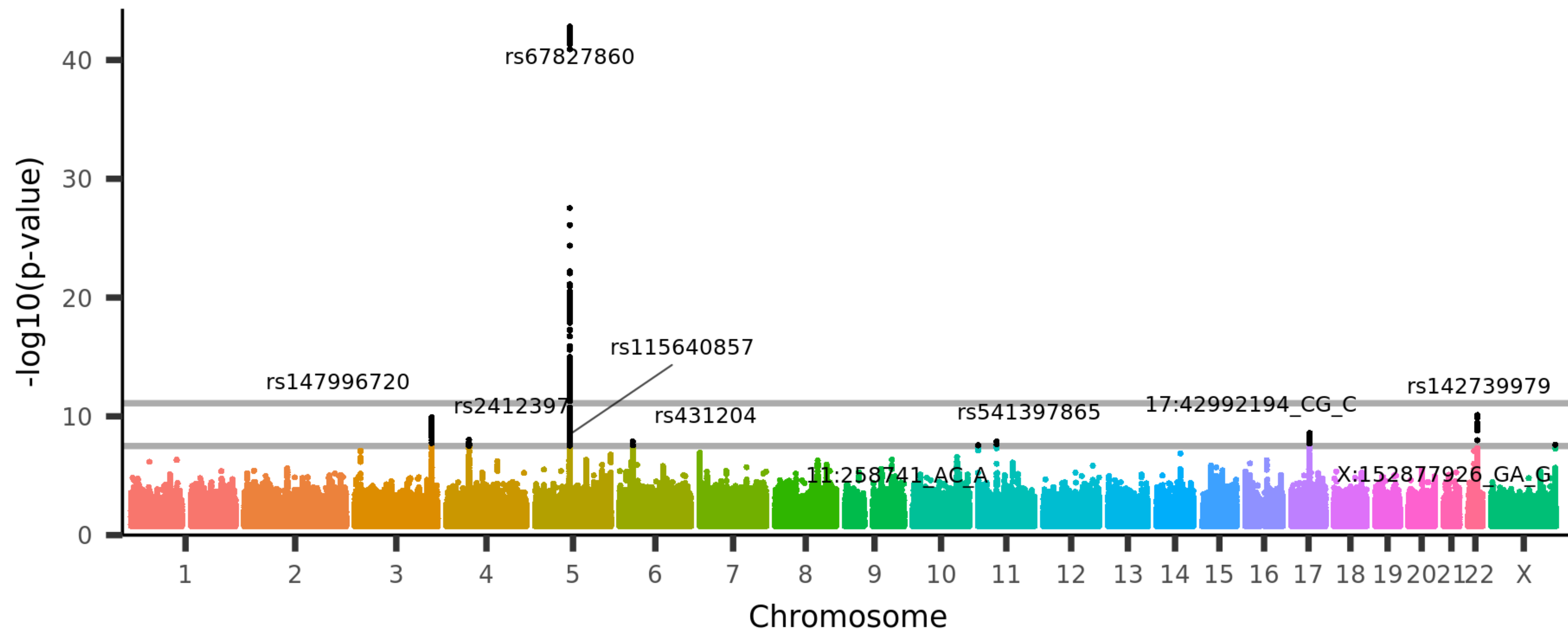

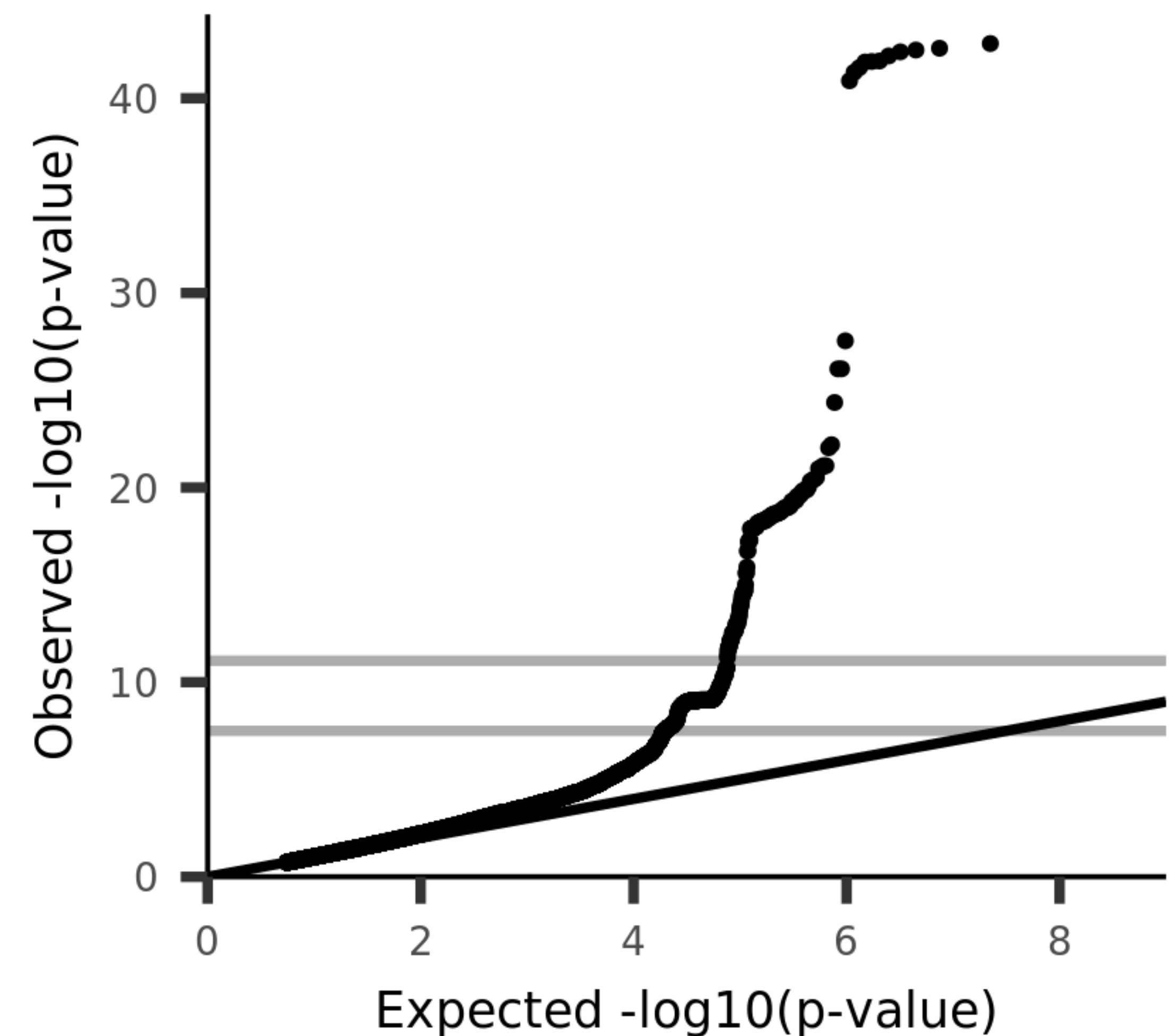

UKB_ID 25608, (IDP_dMRI_ProbtrackX_L2_ifo_I)
Weighted-mean L2 in tract left inferior fronto-occipital fasciculus (from dMRI data)