V1861



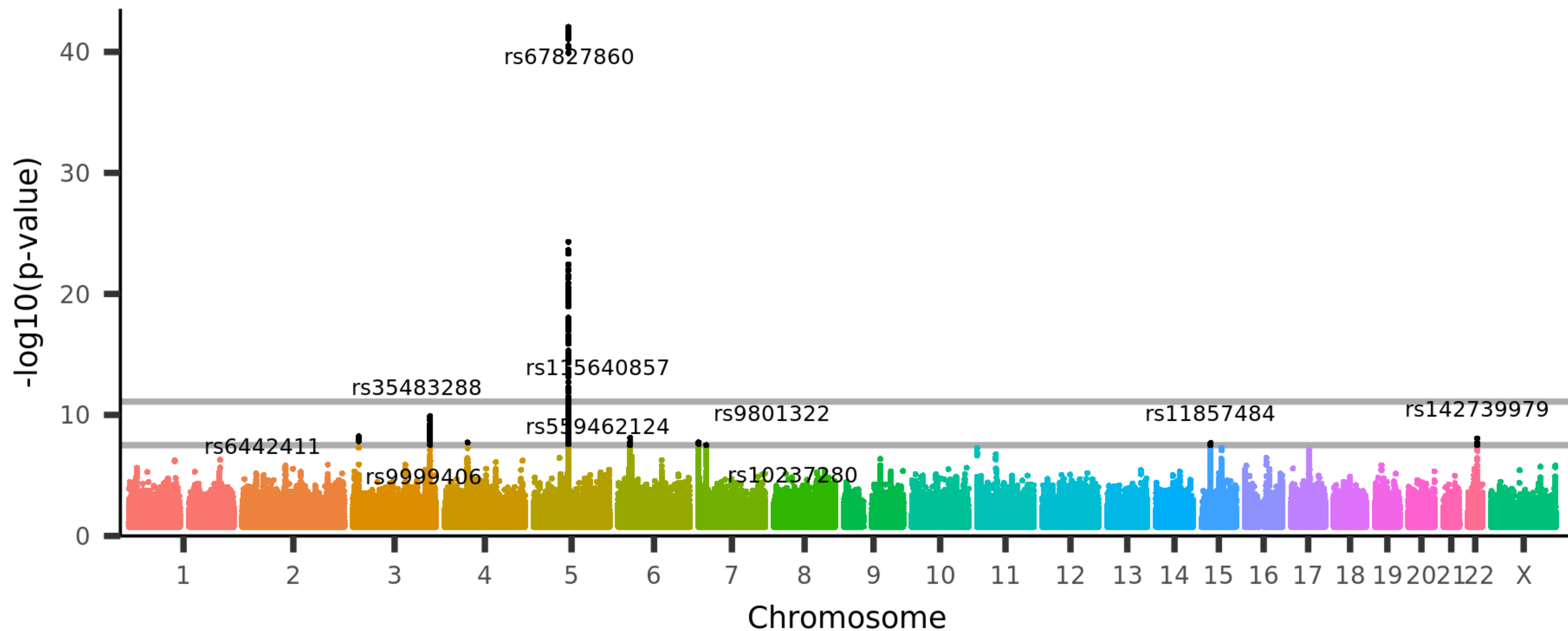

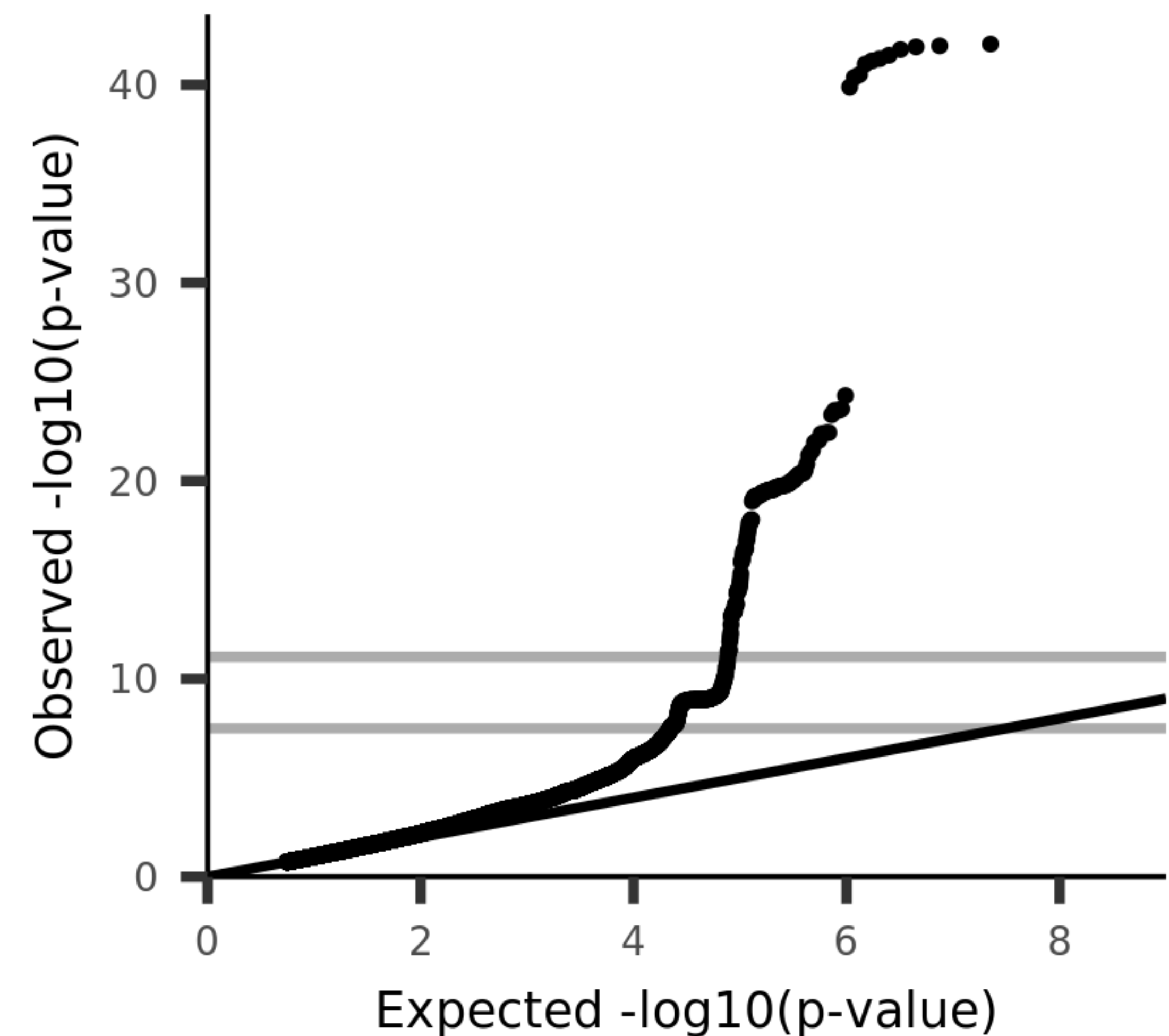

UKB_ID 25609, (IDP_dMRI_ProbtrackX_L2_ifo_r)
Weighted-mean L2 in tract right inferior fronto-occipital fasciculus (from dMRI data)