V1863



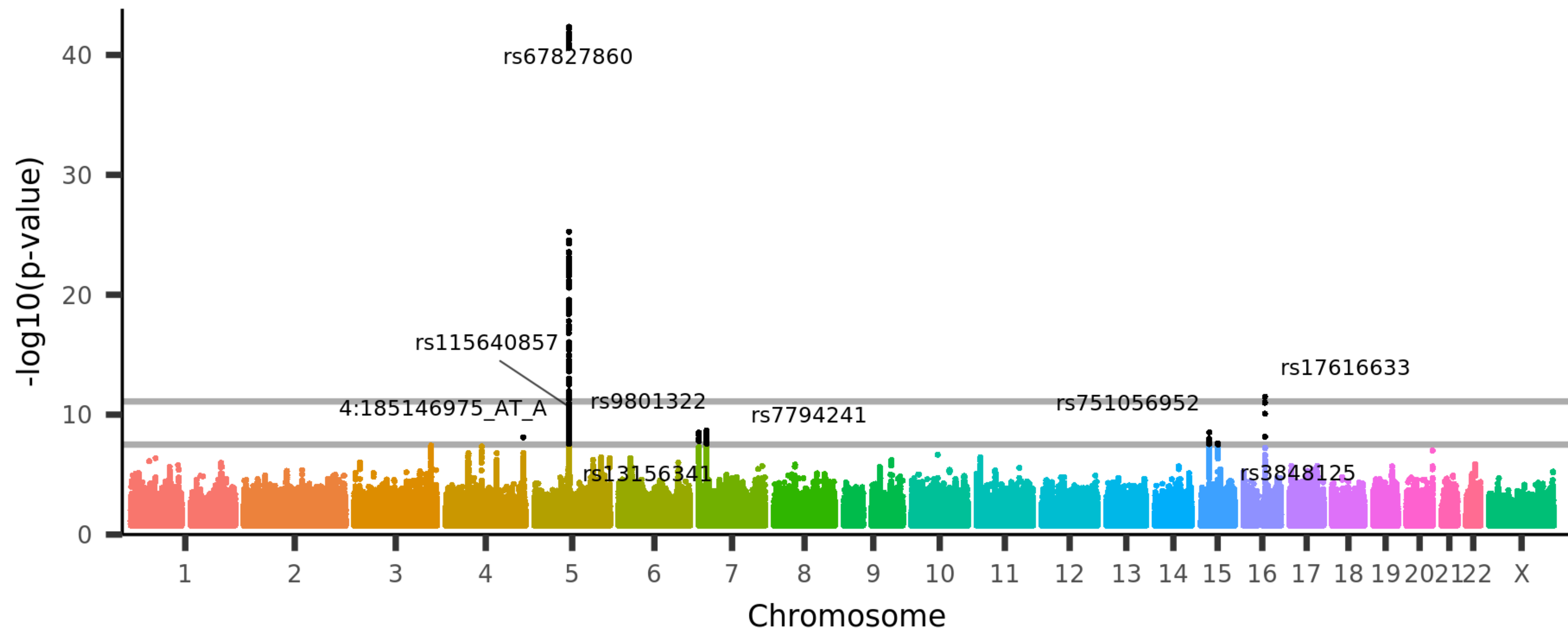

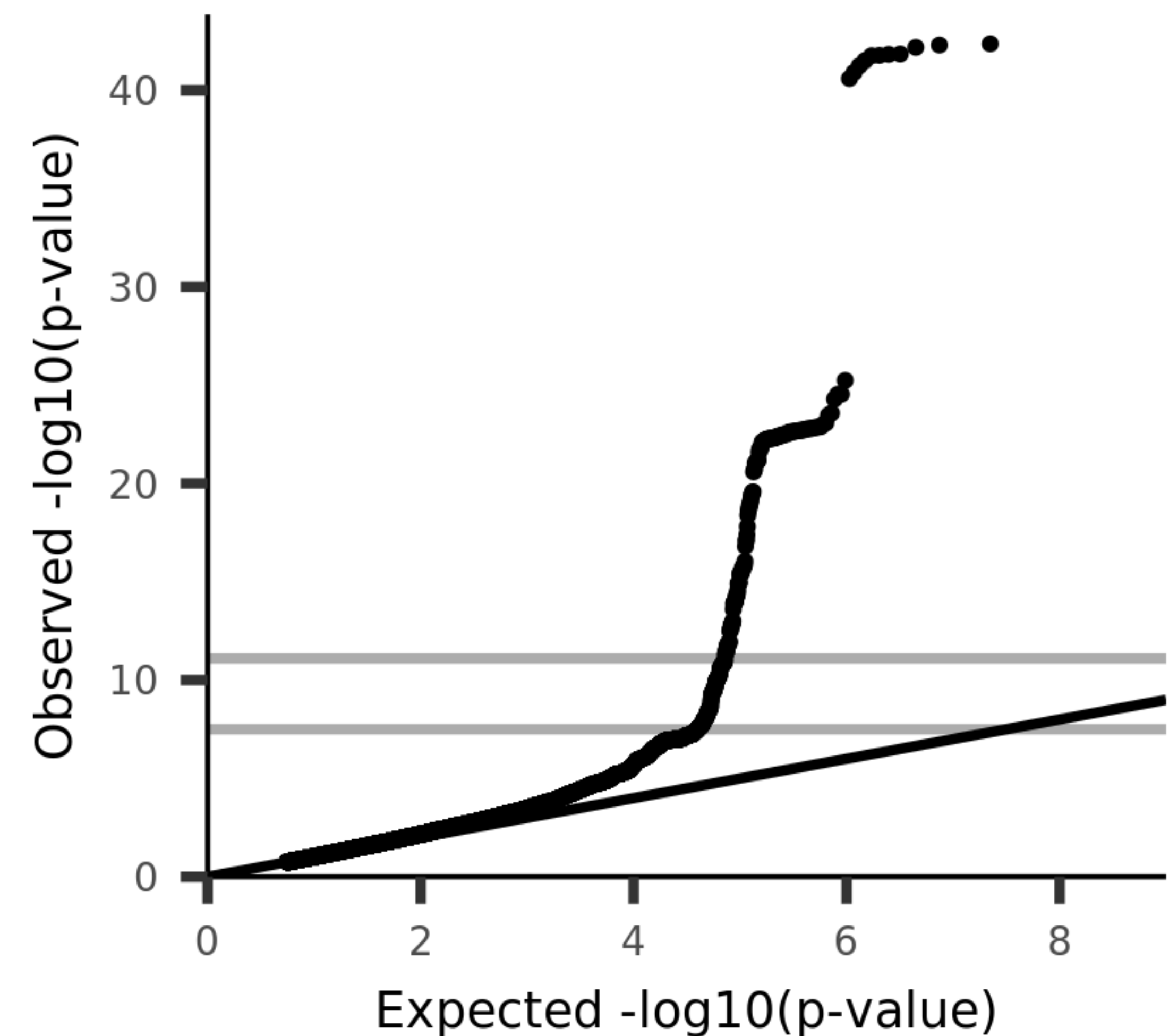

UKB_ID 25611, (IDP_dMRI_ProbtrackX_L2_ilf_r)
Weighted-mean L2 in tract right inferior longitudinal fasciculus (from dMRI data)