V1865



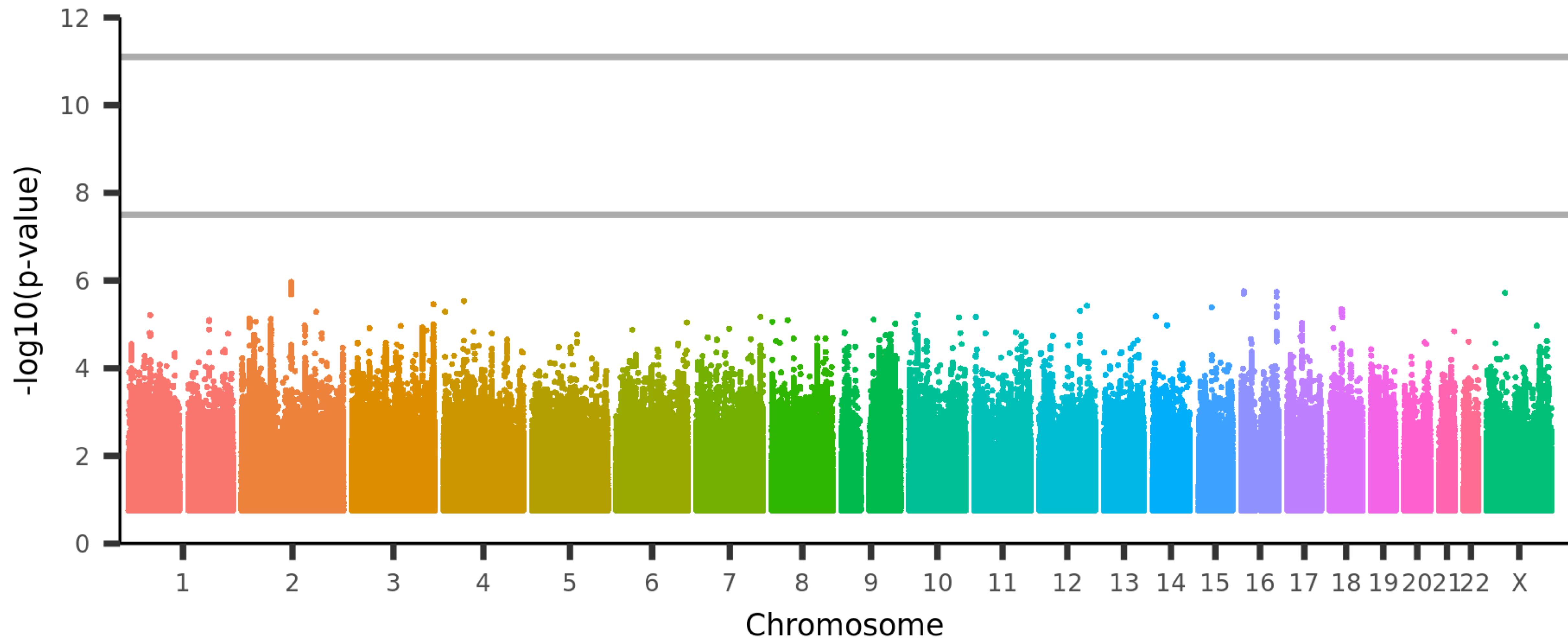

UKB_ID 25613, (IDP_dMRI_ProbtrackX_L2_ml_I)
Weighted-mean L2 in tract left medial lemniscus (from dMRI data)

