V1887



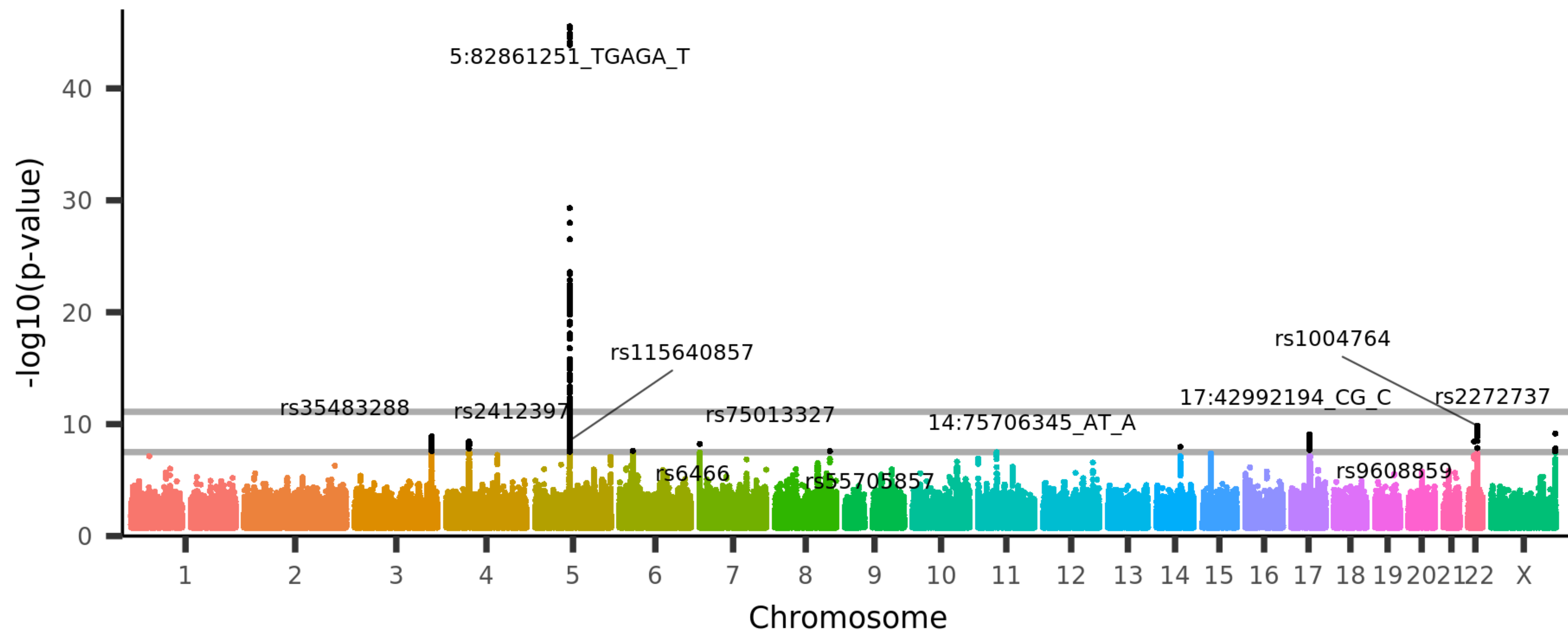

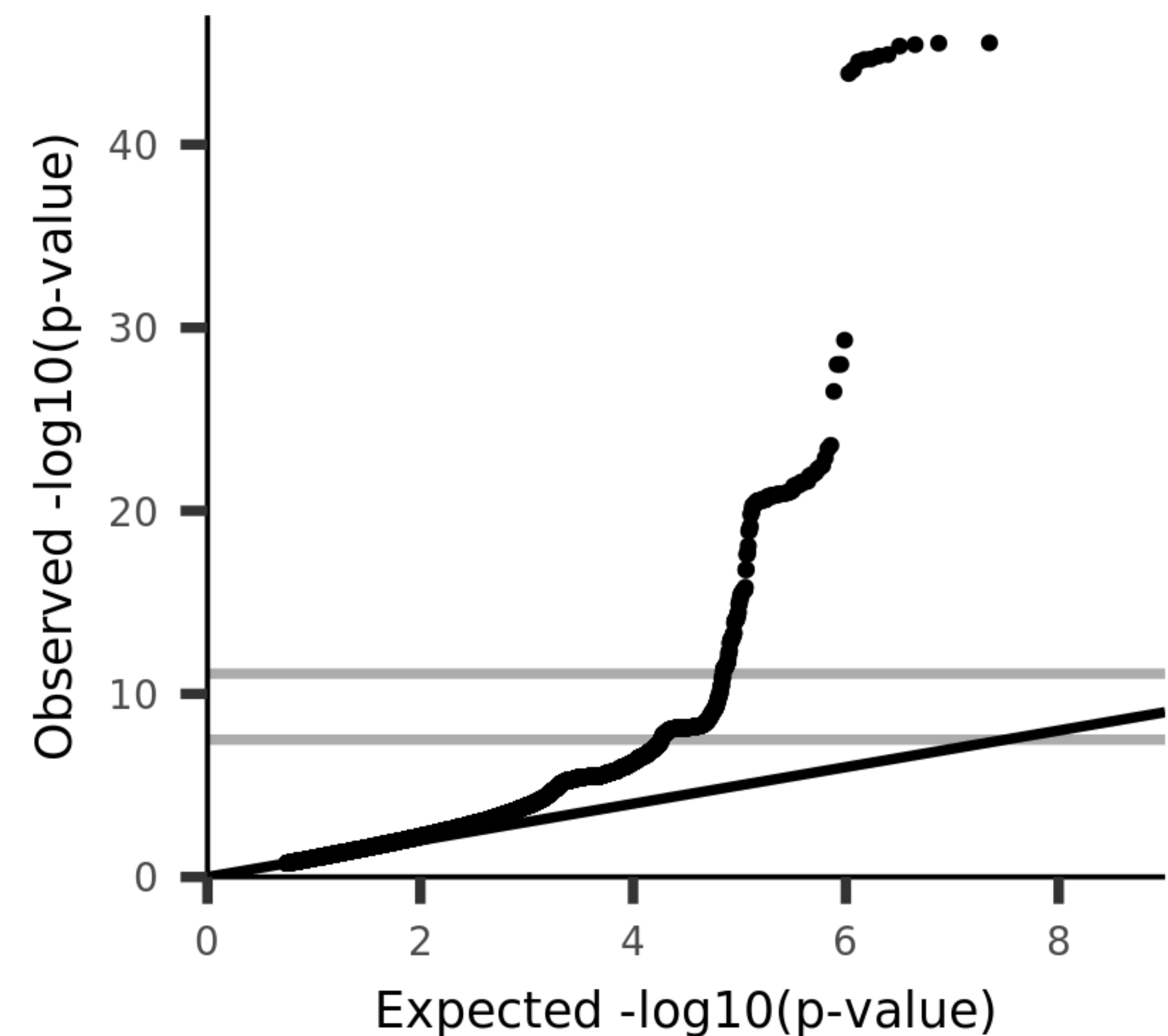

UKB_ID 25635, (IDP_dMRI_ProbtrackX_L3_ifo_I)
Weighted-mean L3 in tract left inferior fronto-occipital fasciculus (from dMRI data)