V1893



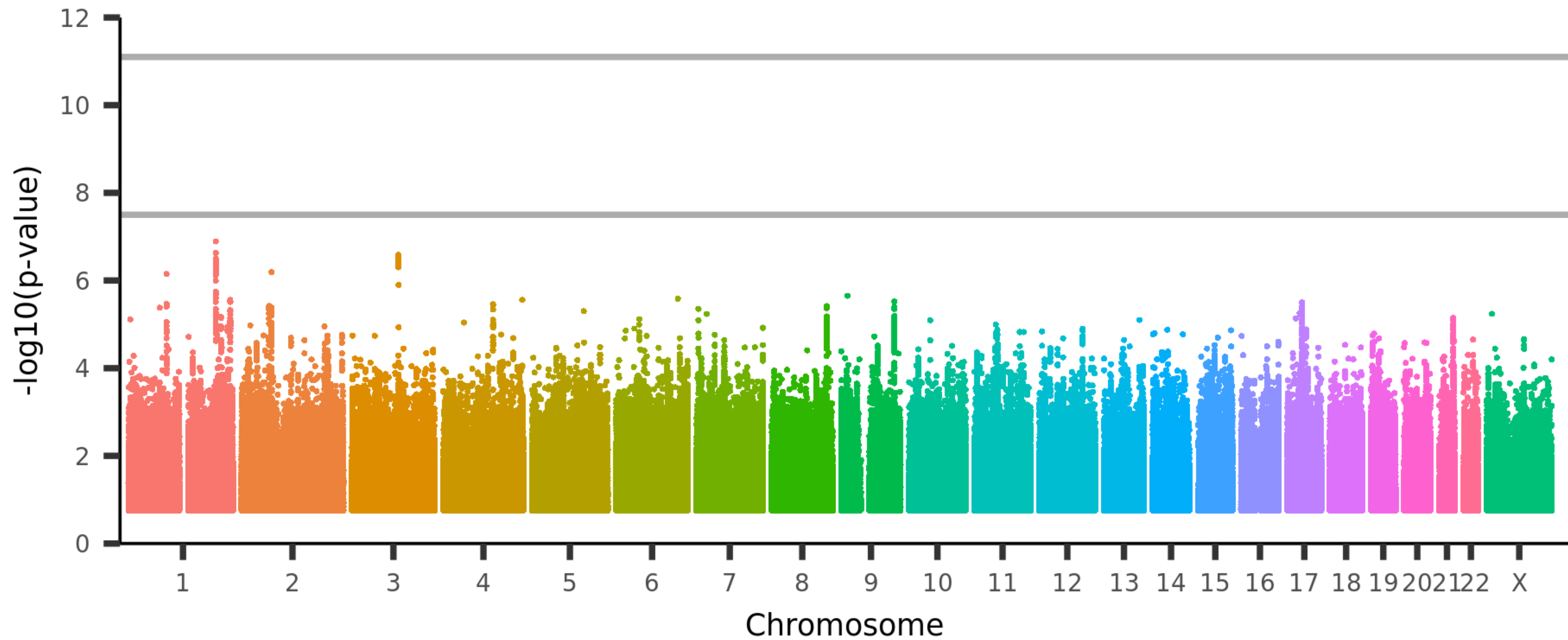

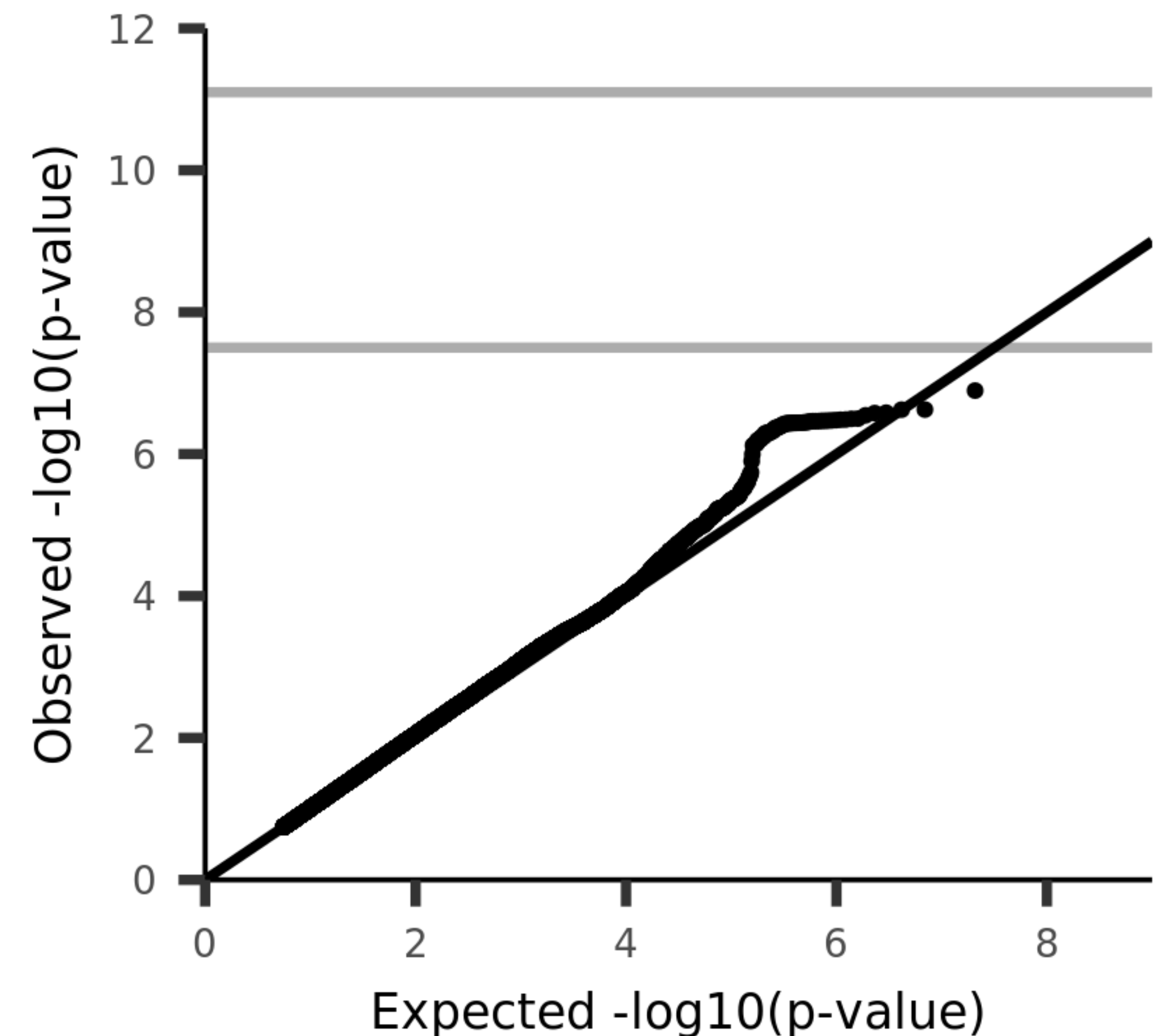

UKB_ID 25641, (IDP_dMRI_ProbtrackX_L3_ml_r)
Weighted-mean L3 in tract right medial lemniscus (from dMRI data)