V1900



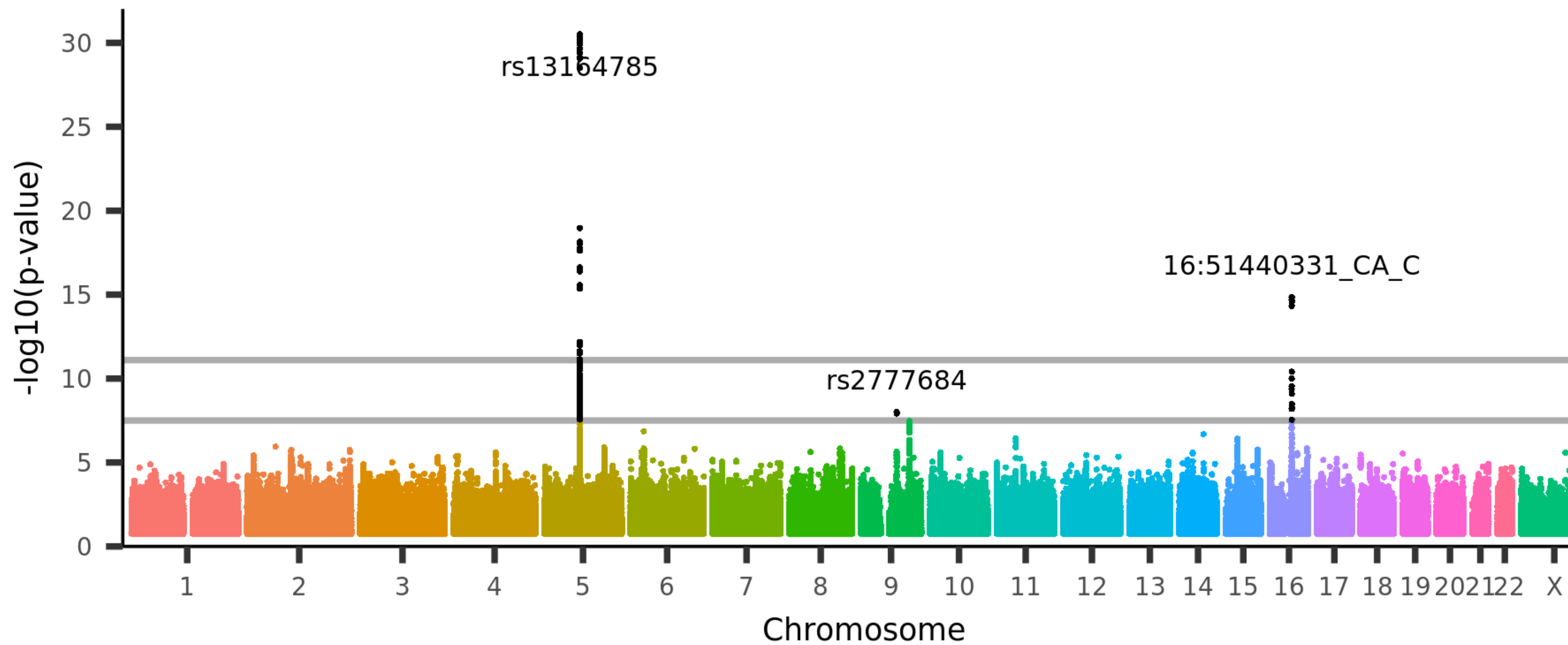

UKB_ID 25648, (IDP_dMRI_ProbtrackX_L3_unc_I)
Weighted-mean L3 in tract left uncinate fasciculus (from dMRI data)

