V1901



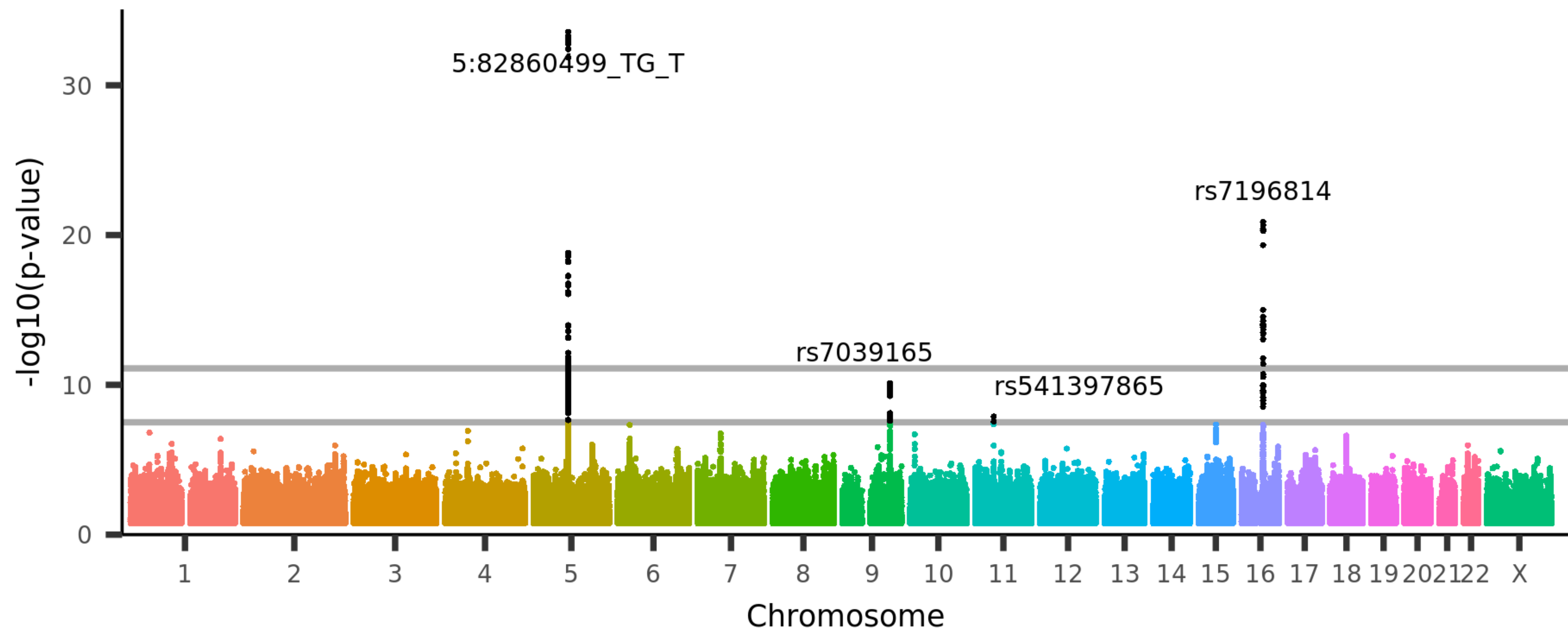

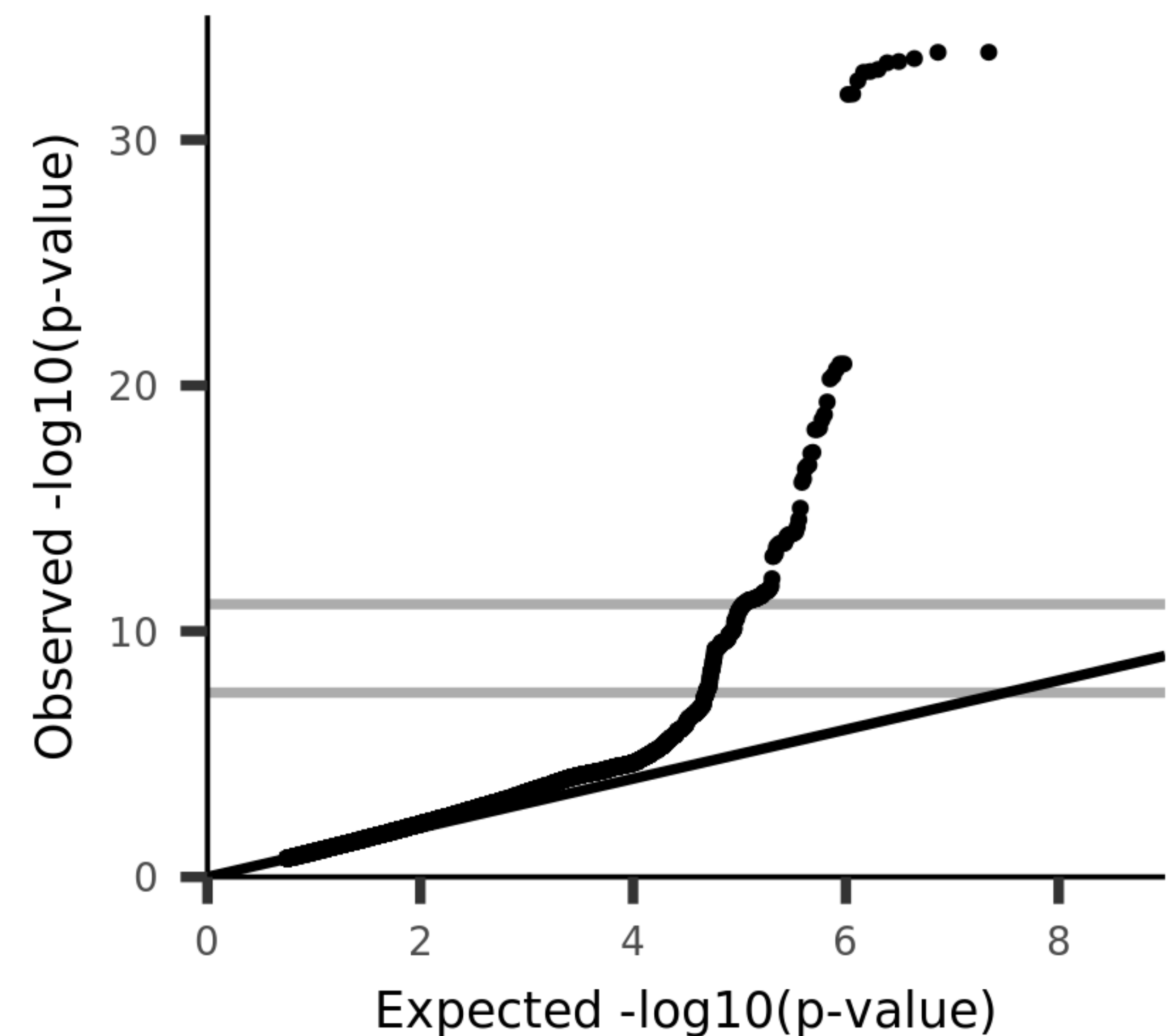

UKB\_ID 25649, (IDP\_dMRI\_ProbtrackX\_L3\_unc\_r)  
Weighted-mean L3 in tract right uncinate fasciculus (from dMRI data)