V1911



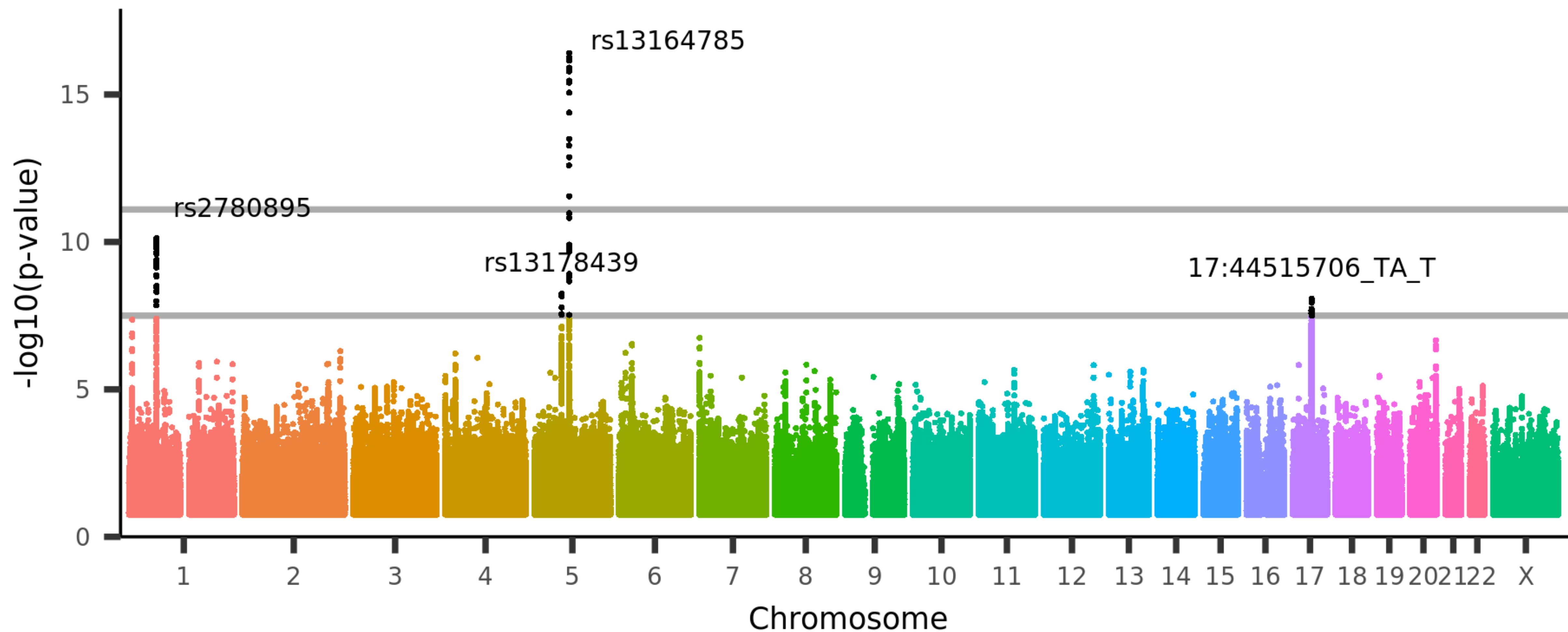

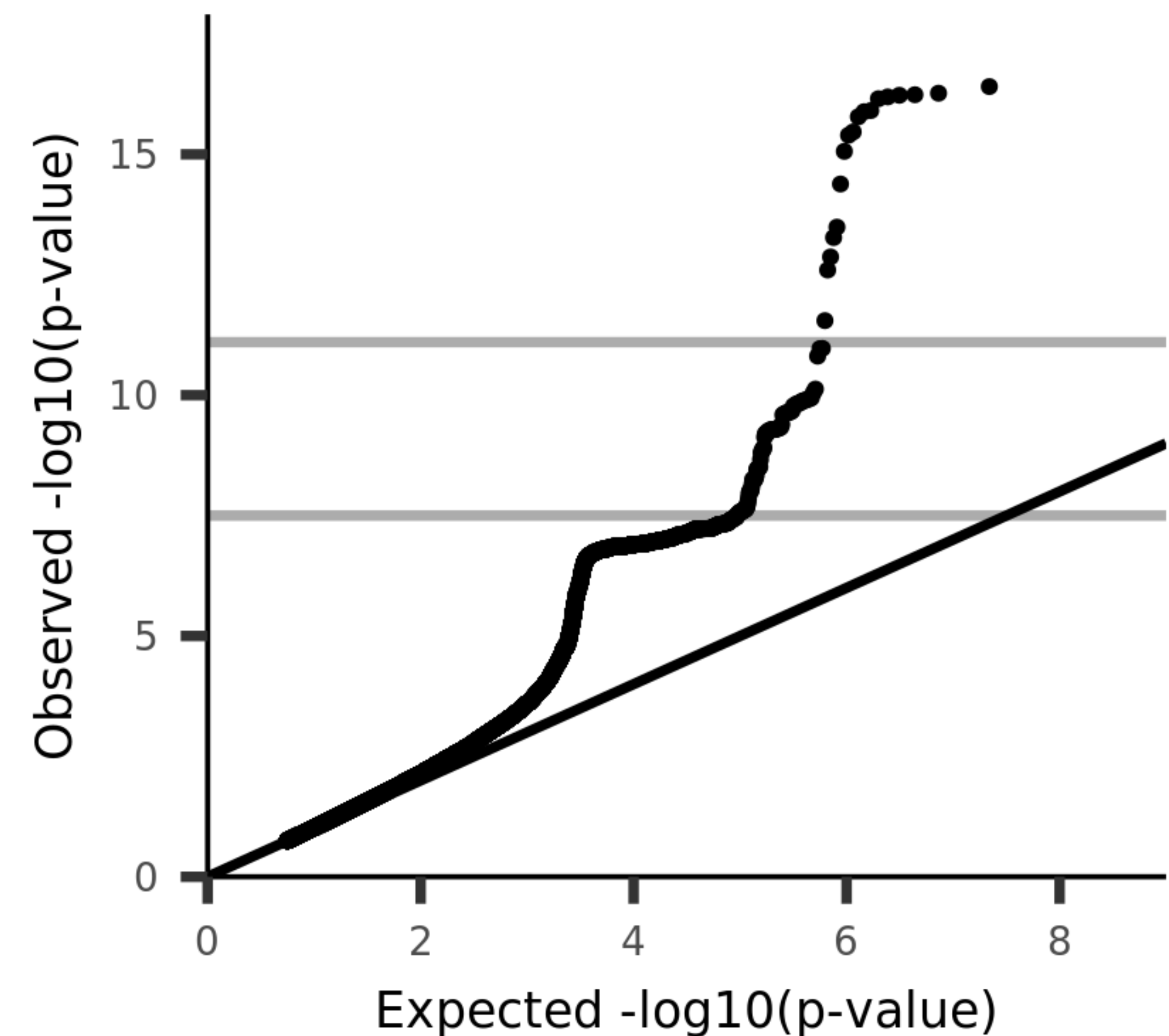

UKB_ID 25353, (IDP_dMRI_TBSS_ICVF_Medial_lemniscus_L)

Mean ICVF (intra-cellular volume fraction) in medial lemniscus (left) on FA (fractional anisotropy) skeleton (from dMRI data)