V2092



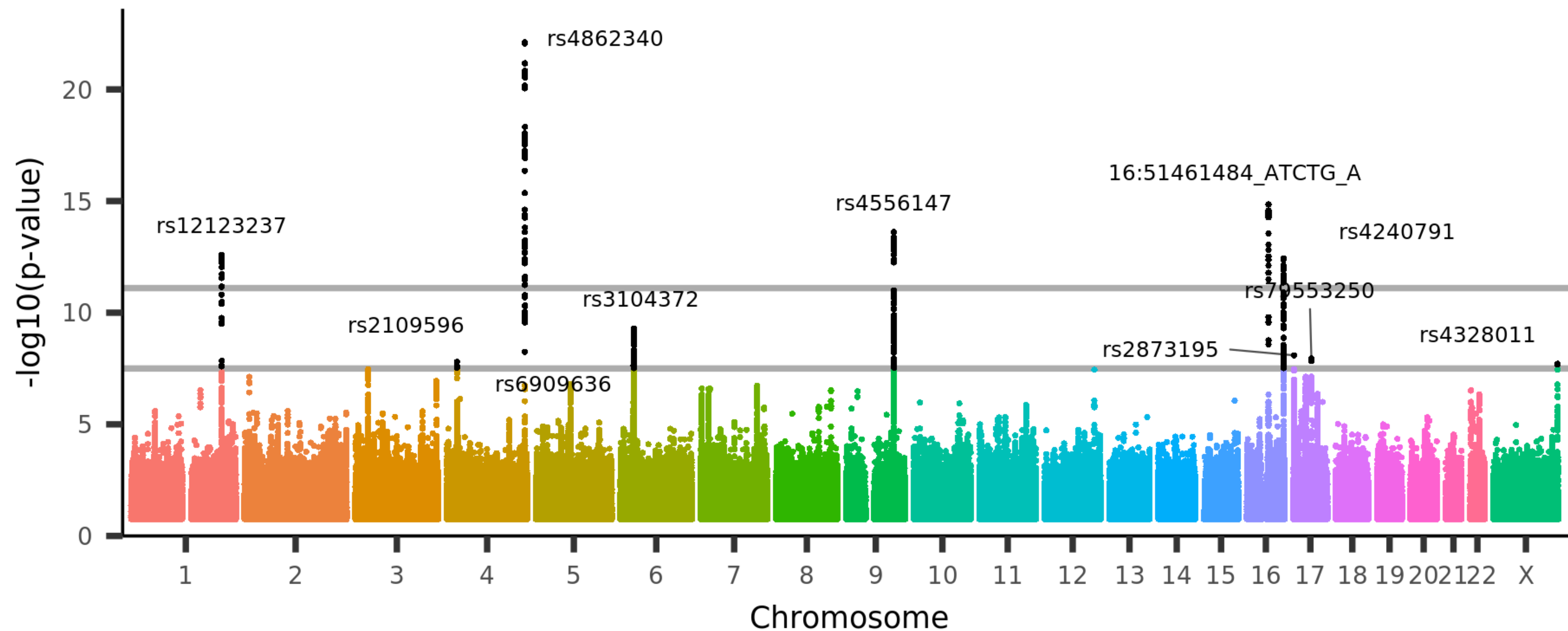

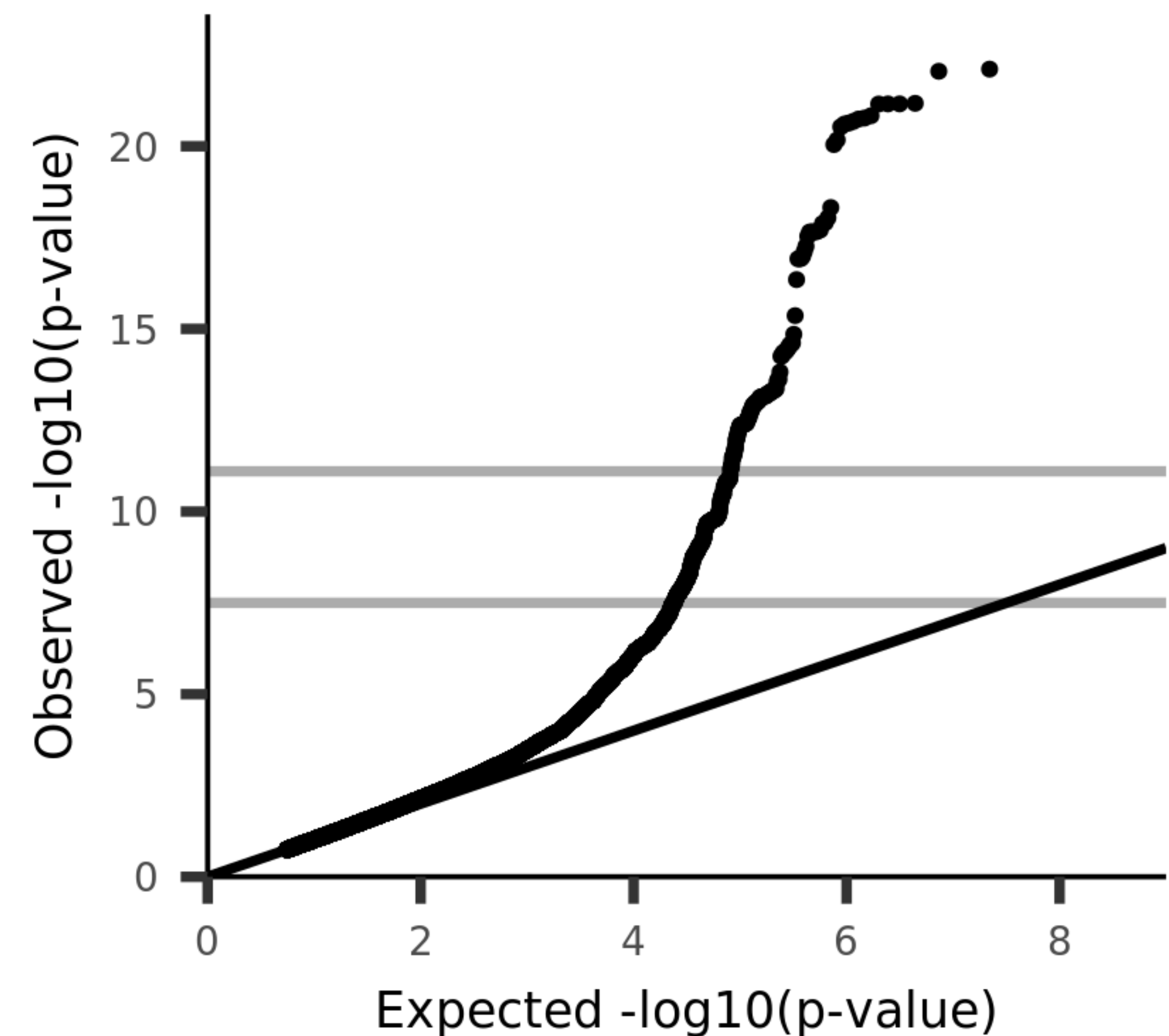

UKB_ID 25480, (IDP_dMRI_TBSS_ISOVF_Superior_longitudinal_fasciculus_R)

Mean ISOVF (isotropic or free water volume fraction) in superior longitudinal fasciculus (right) on FA (fractional anisotropy) skeleton (from dMRI dat