V2093



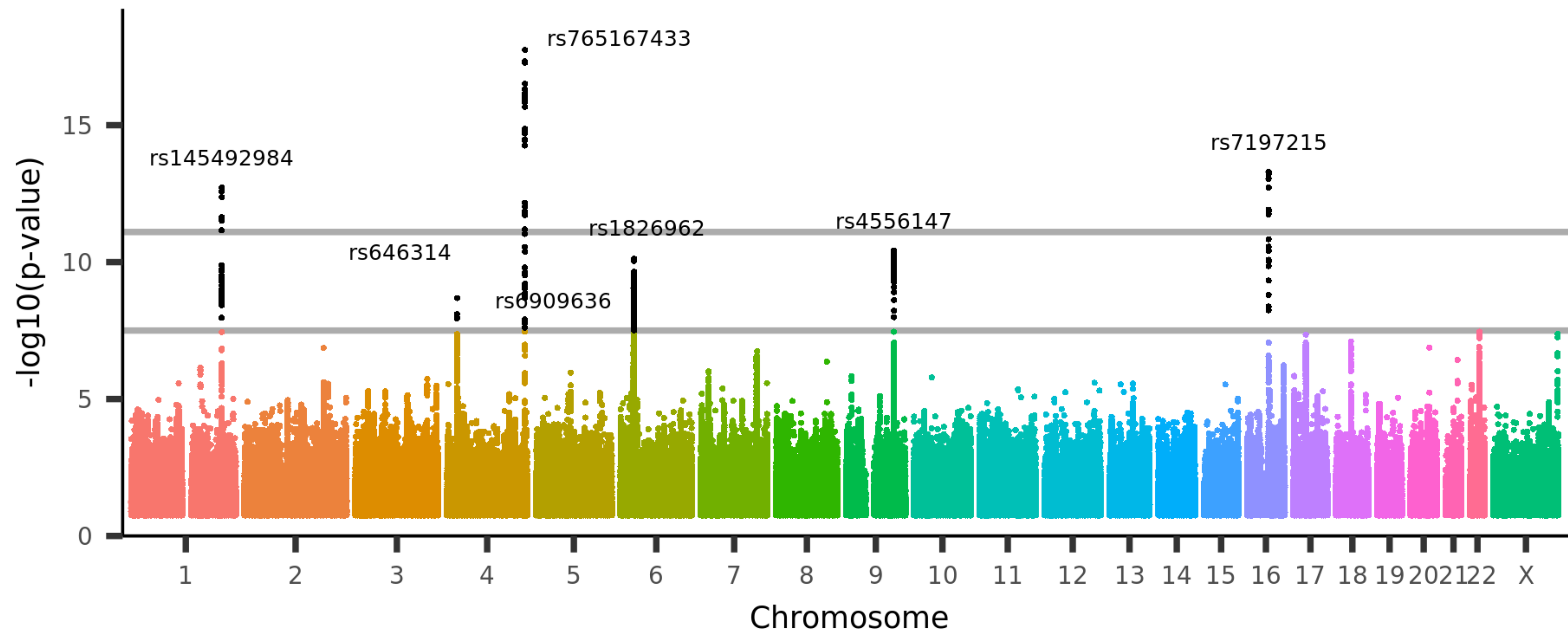

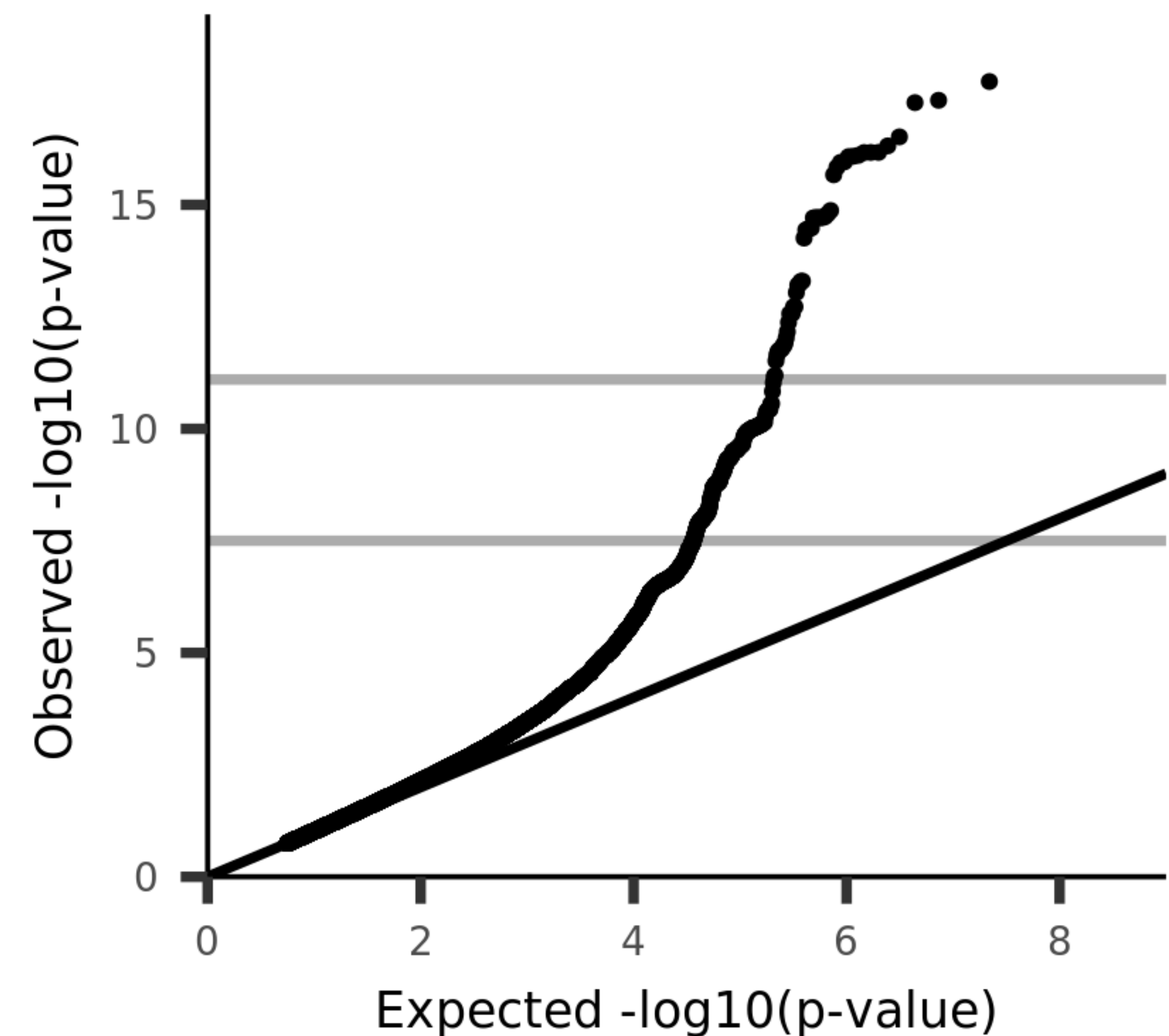

UKB_ID 25481, (IDP_dMRI_TBSS_ISOVF_Superior_longitudinal_fasciculus_L)

Mean ISOVF (isotropic or free water volume fraction) in superior longitudinal fasciculus (left) on FA (fractional anisotropy) skeleton (from dMRI data)