V2095



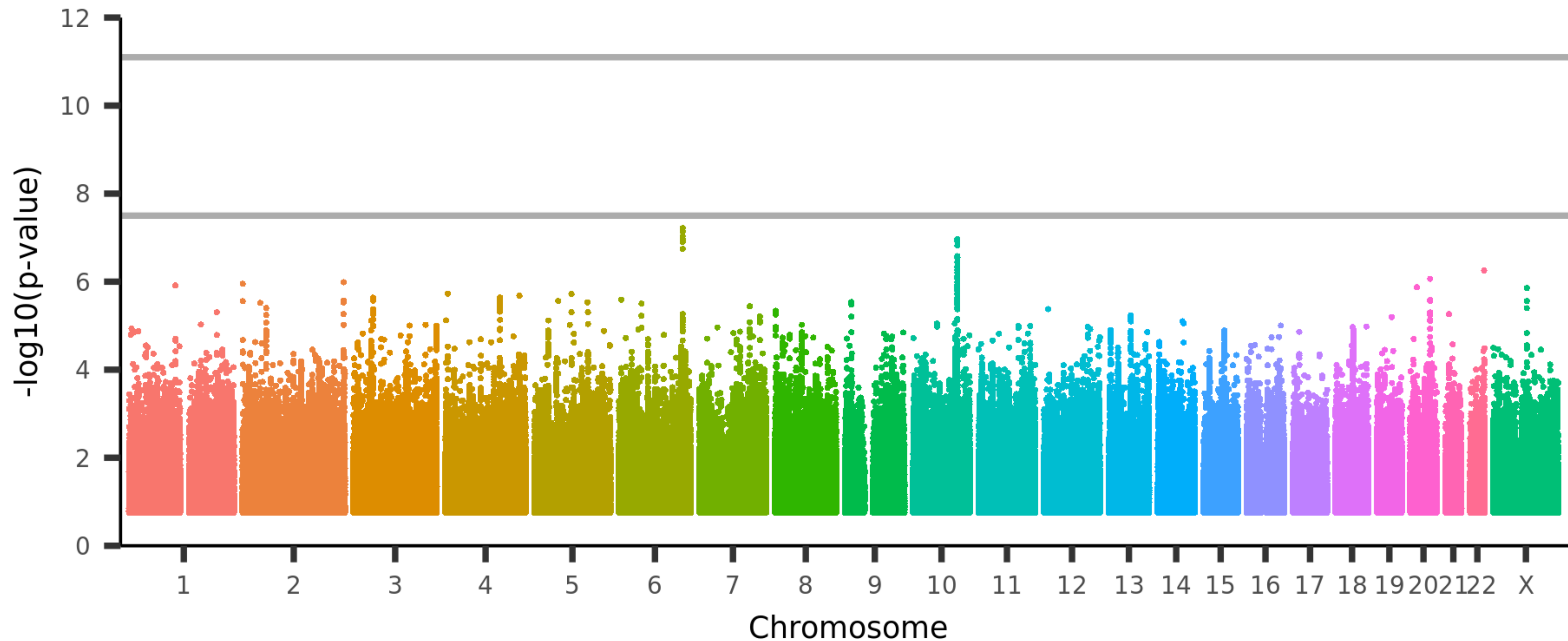

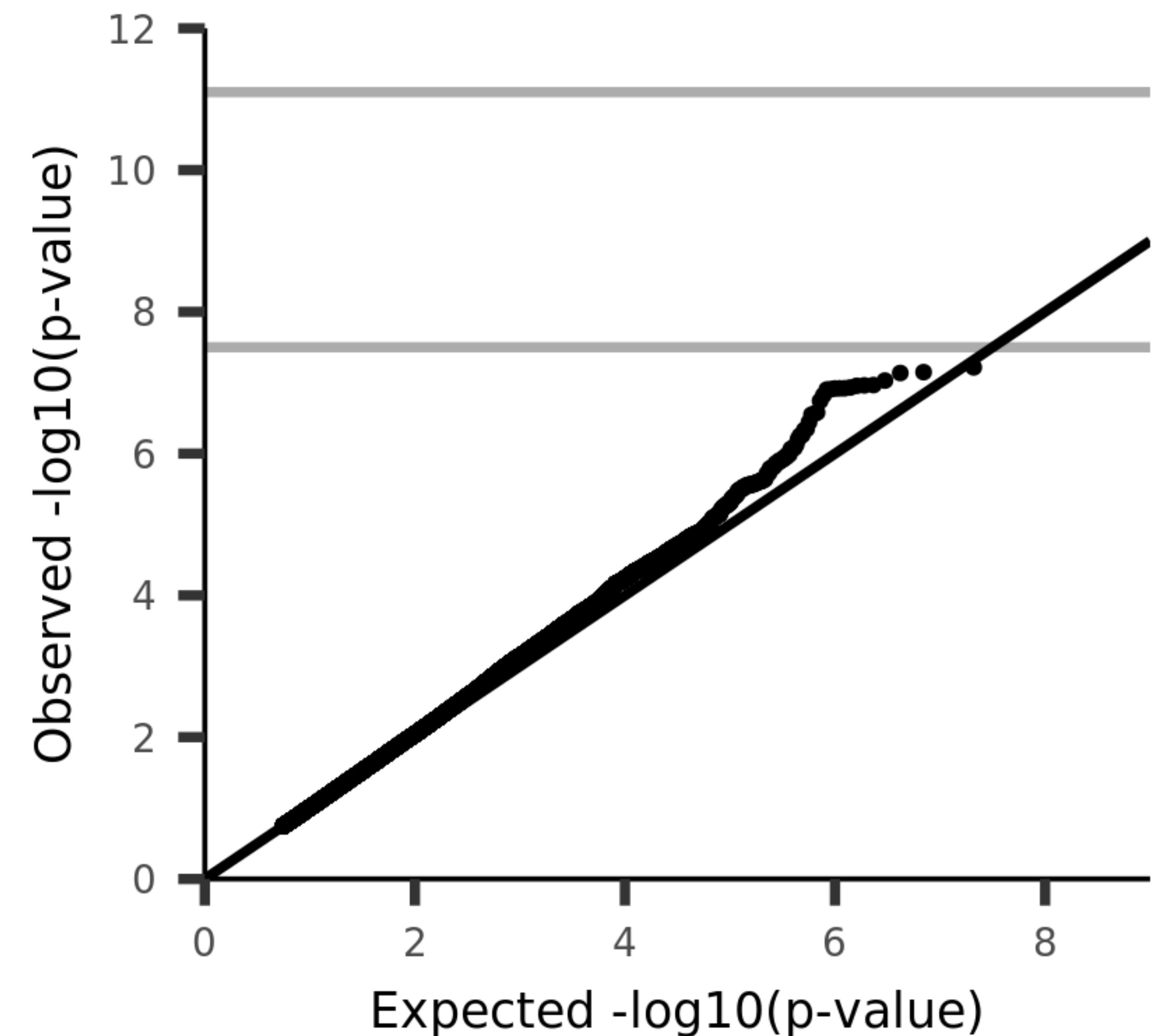

UKB_ID 25483, (IDP_dMRI_TBSS_ISOVF_Superior_fronto-occipital_fasciculus_L)

Mean ISOVF (isotropic or free water volume fraction) in superior fronto-occipital fasciculus (left) on FA (fractional anisotropy) skeleton (from dMRI)