V2112



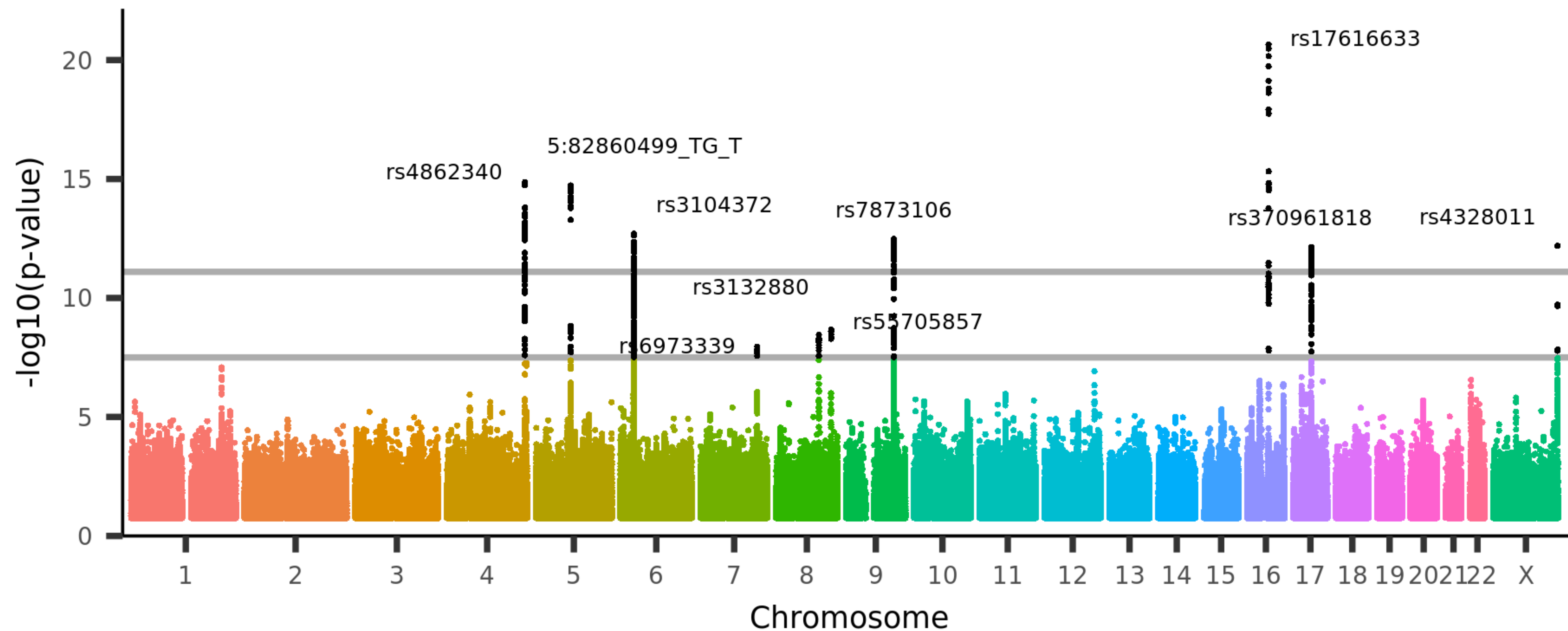

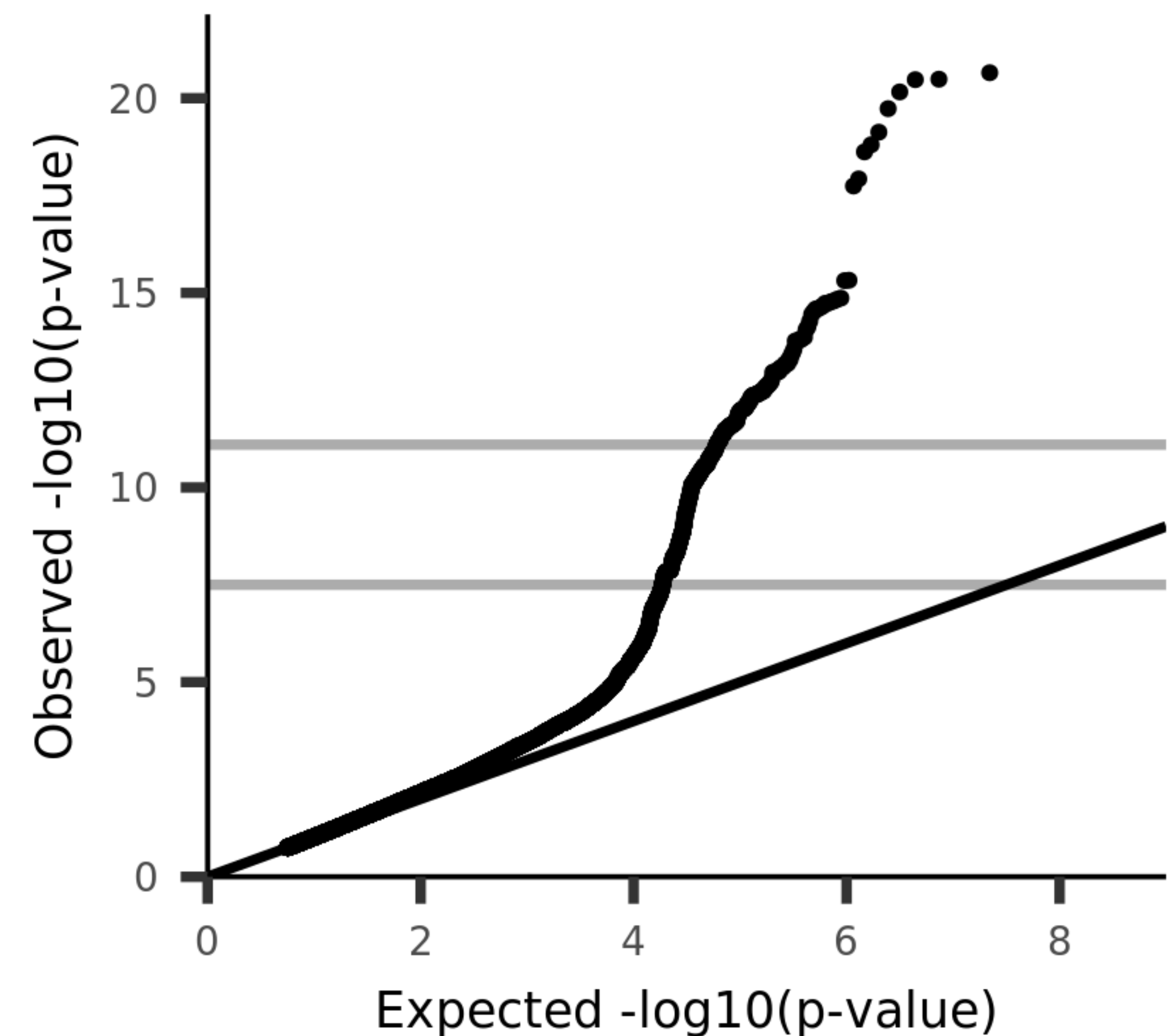

UKB_ID 25716, (IDP_dMRI_ProbtrackX_ISOVF_ifo_I)

Weighted-mean ISOVF (isotropic or free water volume fraction) in tract left inferior fronto-occipital fasciculus (from dMRI data)